TITLE PAGE

Title: Diagnostic performance of echocardiography in detecting and differentiating cardiac amyloidosis: a systematic review and meta-analysis.

Authors:

Zihang Zhang*1, Yunjie Chen*1, Yuanzhou Cao2, Xinyi Xie1, Kangming Ji1, Chuang

Yang^{†1}, Lijun Qian^{†1}

Affiliation:

¹ Department of Geriatrics, The First Affiliated Hospital with Nanjing Medical University, Nanjing 210029, China;

² School of Mathematical Sciences, Nanjing Normal University, Nanjing 210029, China

Correspondence to: Lijun Qian, lijunqian@njmu.edu.cn; Chuang Yang,

<u>yang@njmu.edu.cn</u>

* Drs Zhang and Chen are co-first authors.

Running title:

Differentiating Cardiac Amyloidosis with Echocardiography

Contributions:

(I)Conception and design: Lijun Qian; (II) Administrative support: Lijun Qian; (III) Provision of study materials or patients: All authors; (IV) Collection and assembly of data: Zihang Zhang, Yunjie Chen; (V) Data process and analysis: Yuanzhou Cao, Zihang Zhang, Yunjie Chen; (VI) Data interpretation: Zihang Zhang, Yunjie Chen; (VII) Manuscript writing: All authors; (VIII) Final approval of manuscript: All authors.

Diagnostic performance of echocardiography in detecting and differentiating cardiac amyloidosis: a meta-analysis

Abstract

Aims: This meta-analysis aimed to evaluate the diagnostic performance of echocardiographic parameters for cardiac amyloidosis (CA), with a focus on subtype stratification and comparisons with healthy controls.

Methods and Results: A comprehensive search identified 26 studies published before February 2025, encompassing 3,802 patients. Compared to healthy individuals, CA patients demonstrated significant echocardiographic abnormalities, including reduced left ventricular ejection fraction (LVEF; WMD = -10.65, 95% CI: [-11.84, -9.46]), increased left atrial volume index (WMD = +15.87, 95% CI: [14.35, 17.38]), and thickened posterior wall (WMD = +5.14, 95% CI: [4.85, 5.42]). Subtype analyses revealed that transthyretin cardiac amyloidosis (ATTR-CA) was associated with more pronounced systolic dysfunction than light-chain cardiac amyloidosis (AL-CA), evidenced by lower global longitudinal strain (WMD = -2.02, 95% CI: [-2.66, -1.37]), reduced LVEF (WMD = -5.31, 95% CI: [-6.63, -3.99]), and diminished tricuspid annular plane systolic excursion (WMD = -1.59, 95% CI: [-2.23, -0.95]). Additionally, ATTR-CA patients exhibited greater ventricular wall thickening in both posterior wall (WMD = +1.87, 95% CI: [1.51, 2.23]) and interventricular septum (WMD = +2.24, 95% CI: [1.85, 2.63]).

Conclusion: Echocardiography plays a pivotal role in diagnosing CA and

distinguishing between AL-CA and ATTR-CA. Key indices such as LVEF and global longitudinal strain are especially valuable for early detection, while subtype-specific patterns highlight distinct underlying pathophysiologies, offering guidance for tailored diagnostic and therapeutic strategies.

Keywords: cardiac amyloidosis, echocardiography, global longitudinal strain, immunoglobulin light-chain amyloidosis, transthyretin amyloidosis.

Introduction

Cardiac amyloidosis (CA) is a rare yet life-threatening cardiovascular disorder, characterised by the extracellular deposition of misfolded amyloid fibrils within cardiac tissue (1). This pathological accumulation leads to progressive structural and functional deterioration, increased myocardial stiffness, impaired diastolic function, and ultimately, heart failure (2). Of the more than 30 known amyloid precursor proteins, the two principal subtypes of CA are immunoglobulin light-chain amyloidosis (AL-CA) and transthyretin amyloidosis (ATTR-CA) (3-5). The prognosis of CA remains poor, with a median survival ranging from 6 months to 5 years for AL-CA and 3 to 5 years for ATTR-CA (6-8). Given the aggressive nature and high mortality associated with this condition, early and accurate diagnosis is imperative to facilitate timely intervention, slow disease progression, and improve patient outcomes.

Echocardiography, a widely utilised non-invasive imaging modality, plays a pivotal role in assessing cardiac structure and function, diagnosing suspected CA, and guiding longterm disease management (9). Advanced echocardiographic techniques, such as myocardial strain imaging and tissue Doppler imaging, have been explored as potential diagnostic markers for CA. These modalities allow for the evaluation of myocardial deformation and systolic function, which are often impaired in CA patients (10, 11). However, despite these advancements, the diagnostic performance and reliability of specific echocardiographic parameters in differentiating CA from other cardiomyopathies, as well as distinguishing between AL-CA and ATTR-CA, remain uncertain (12).

Although echocardiography provides valuable insights into CA-associated cardiac abnormalities, the lack of consensus on standardized echocardiographic parameters limits its clinical applicability (4, 12). Many studies in this field are constrained by small sample sizes, heterogeneity in methodology, and variations in diagnostic criteria, thereby making it challenging to establish definitive conclusions (13). Furthermore, limited research has systematically compared echocardiographic indices between AL-CA and ATTR-CA, impeding the development of subtype-specific diagnostic and prognostic strategies. A comprehensive synthesis of existing data is therefore essential to address this gap.

This meta-analysis aims to systematically compare echocardiographic cardiac function indices between CA patients and healthy individuals, as well as between AL-CA and ATTR-CA subtypes. The study seeks to provide evidence-based insights into the diagnostic value of echocardiographic markers in CA. By identifying key echocardiographic differences between AL-CA and ATTR-CA, this meta-analysis will contribute to improving early detection, refining risk stratification, and facilitating personalized disease management. Additionally, these findings may inform future research and contribute to the optimization of echocardiographic protocols, thereby enhancing diagnostic accuracy and clinical decision-making.

Methods

This systematic review and meta-analysis were conducted in accordance with the Preferred Reporting Items for Systematic Reviews and Meta-Analyses (PRISMA) guidelines (14). As this study was based on publicly available data, approval from an institutional review board was not required.

Study Selection

A comprehensive literature search was conducted across PubMed, Embase, and the Cochrane Library to identify relevant studies. The following search terms and keywords were used: "cardiac amyloidosis", "light chain", "amyloid transthyretin", "CA", "AL", "ATTR", "echocardiography", "left ventricular ejection fraction(LVEF)", "global longitudinal strain(GLS)", "left atrial volume index(LAVI)", and "tricuspid annular plane systolic excursion(TAPSE)". Original research articles published up to February 2025 that reported echocardiographic findings in CA patients were included.

Selection Criteria

A total of 758 potentially relevant articles were identified through the initial database search. Following a rigorous screening process, 26 studies met the eligibility criteria and were included in the final analysis. Studies were considered eligible if they met the following inclusion criteria: (i) Reported complete study data, (ii) Investigated echocardiographic parameters in cardiac amyloidosis, (iii) Exclusively studied CA patients without other cardiomyopathies, (iv) Were published in English with full-text availability, (v) Included either healthy controls vs. CA patients or comparisons between AL-CA and ATTR-CA patients.

Studies were excluded if they met any of the following exclusion criteria: (i) Contained incomplete or missing data, (ii) Utilized non-echocardiographic imaging modalities (e.g., cardiac magnetic resonance imaging), (iii) Included patients with additional coexisting cardiac diseases, (iv) Were review articles or case reports, (v) Contained overlapping patient cohorts (e.g., studies with similar recruitment intervals from the same institution).

Data Collection

Two independent researchers assessed study eligibility using a standardized data extraction form, with a third reviewer verifying the data for consistency and accuracy. The following key study characteristics were extracted: Study name and design, Echocardiographic equipment used, Patient nationality, Number of patients and their mean age, Type of cardiac amyloidosis (AL-CA or ATTR-CA), and Major echocardiographic findings. All echocardiographic parameters were analyzed as continuous variables. For each included study, the mean, standard deviation, and sample size were extracted for both the experimental and control groups.

Quality Assessment

To assess the methodological quality of the included studies, two researchers independently evaluated the risk of bias using the Cochrane Collaboration's tool (RevMan V5.4) (15). The following six domains of bias were systematically assessed: Selection bias: Random sequence generation and allocation concealment, Performance

bias: Blinding of participants and study personnel, Detection bias: Blinding of outcome assessment, Attrition bias: Incomplete outcome data, and Reporting bias: Selective reporting. Each study was assigned a rating of "high," "low," or "unclear" risk of bias, with discrepancies resolved through discussion with the corresponding author. Bias risk plots and summary tables were generated to provide a visual representation of study quality.

Statistical Analysis

Meta-analysis was conducted using RevMan V5.4, applying a fixed-effect model to synthesize data across studies. Heterogeneity was assessed using the Cochrane Q test and the I² statistic, with the chi-square test employed to quantify its magnitude. If substantial heterogeneity was detected, potential sources were explored, and results were discussed accordingly. To evaluate publication bias, Begg's funnel plot visual inspection and Egger's regression test were performed. A p-value <0.05 was considered to indicate statistical significance.

Results

Study Characteristics

A total of 758 articles were identified through the literature search (Figure 1). Following the removal of 98 duplicates and the exclusion of 261 review articles or case reports, 235 articles were deemed irrelevant to the study focus. Among the remaining 134 articles, 18 were excluded due to incomplete data, 19 for utilizing nonechocardiographic imaging modalities including cardiac magnetic resonance imaging (CMR), 42 for including patients with coexisting cardiac diseases, 19 due to the unavailability of full-text access, and 10 for potential patient overlap (similar recruitment intervals from the same location). Ultimately, 26 studies met the inclusion criteria and were incorporated into the final analysis (16-41).

The fundamental study characteristics are summarized in Tables 1 and 2. Eighteen studies provided echocardiographic data comparing CA patients with healthy controls, whereas nine studies included comparisons between AL-CA and ATTR-CA patients (with one study being duplicated). The risk of bias across these studies is illustrated in Figure 2, while Figures 3–5 depict the comparative analysis between CA patients and healthy controls, and Figures 6–7 compare echocardiographic parameters between AL-CA and ATTR-CA.

Impact of CA on Left Ventricular Systolic Function

To evaluate differences in left ventricular systolic function between CA patients and healthy controls, LVEF and GLS were assessed. LVEF, a fundamental indicator of cardiac function, demonstrated significant predictive value for CA, with a weighted mean difference (WMD) of 10.65 (95% CI: [9.46, 11.84]; P < 0.00001) and low heterogeneity ($I^2 = 29\%$). GLS, derived from speckle-tracking echocardiography, also exhibited predictive significance but yielded a lower pooled effect size (WMD = -6.94; 95% CI: [-7.32, -6.56]; P < 0.00001) with substantial heterogeneity ($I^2 = 86\%$). The funnel plot analysis indicated no significant publication bias in this study.

Impact of CA on Left Ventricular Diastolic Function

To examine differences in left ventricular diastolic function, the following echocardiographic indices were analysed: E/A ratio, E/e' ratio, and LAVI. E/A ratio

(WMD = -0.56; 95% CI: [-0.62, -0.50]; P < 0.00001), E/e' ratio (WMD = -9.28; 95% CI: [-9.83, -8.72]; P < 0.00001) and LAVI (WMD = -15.87; 95% CI: [-17.38, -14.35]; P < 0.00001) were achieved. Among these indices, the E/e' ratio demonstrated the largest effect size (WMD = -9.28), with moderate heterogeneity ($I^2 = 48\%$), indicating high clinical reliability as a diagnostic marker for CA. Although LAVI exhibited the greatest absolute effect size, it was associated with higher heterogeneity ($I^2 = 87\%$). The funnel plot revealed no significant publication bias.

Impact of CA on Wall Thickness and Chamber Size

To explore differences in wall thickness and chamber size (42), the following echocardiographic parameters were analyzed: posterior wall thickness (PWT), interventricular septal thickness at end-diastole (IVSD), and left ventricular end-systolic volume (ESV). CA patients exhibited significant posterior wall thickening, with a weighted mean difference ranging from -5.42 to -4.85 (P < 0.00001) and low heterogeneity (I² = 25%), supporting the robustness of this finding. IVSD demonstrated higher heterogeneity (I² = 81%, P<0.00001), but sensitivity analysis confirmed a statistically significant difference (WMD= -4.69; 95% CI: [-4.95, -4.43]; P < 0.00001). Conversely, the pooled effect size for ESV was not statistically significant (WMD = -0.70; 95% CI: [-3.19, 1.79]; P = 0.58), suggesting no significant difference in chamber size between CA patients and healthy controls. Funnel plot and Egger's test (P = 0.19) confirmed the absence of publication bias.

Impact of AL-CA and ATTR-CA on Cardiac Systolic Function

To compare cardiac systolic function between AL-CA and ATTR-CA subtypes, a

systematic analysis was conducted using: GLS, LVEF, and TAPSE. AL-CA patients exhibited higher absolute GLS values compared to ATTR-CA (WMD= -2.02; 95% CI: [-2.66, -1.37]; P < 0.00001) with moderate heterogeneity (I² = 72%). LVEF was significantly higher in AL-CA than in ATTR-CA (WMD = 5.31; 95% CI: [3.99, 6.63]; P < 0.00001, I² = 0%). TAPSE values were also higher in AL-CA (WMD = 1.59; 95% CI: [0.95, 2.23]; P = 0.38).

These findings suggest that AL-CA patients included in this study demonstrated better myocardial deformation capacity and superior systolic function in both ventricles. This discrepancy may be attributable to the early-stage nature of the study population, where myocardial function in AL-CA had not yet deteriorated significantly. The funnel plot revealed no evidence of publication bias, further supporting the validity of these findings.

Differences in Wall Thickness Between AL-CA and ATTR-CA

To assess ventricular wall thickness differences between AL-CA and ATTR-CA, two key parameters were evaluated: IVSD and PWT. Compared to AL-CA patients, ATTR-CA patients exhibited significantly higher IVSD values (WMD = -2.24; 95% CI: [-2.63, -1.85]; P < 0.00001; I² = 61%) despite higher heterogeneity. Similarly, PWT was significantly greater in ATTR-CA (WMD = -1.87; 95% CI: [-2.23, -1.51]; P < 0.00001; I² = 9%).

These results indicate that ATTR-CA patients exhibit more pronounced structural changes, with greater amyloid deposition and higher susceptibility to myocardial hypertrophy, leading to more severe myocardial dysfunction. This aligns with the

observed differences in systolic function, further supporting the conclusion that ATTR-CA results in more extensive cardiac involvement than AL-CA. The funnel plots revealed no evidence of publication bias, reinforcing the reliability of the findings.

Discussion

This meta-analysis comprehensively evaluated the diagnostic performance of echocardiography in detecting and differentiating cardiac amyloidosis (CA), focusing on comparisons between AL-CA and ATTR-CA. The results underscore that echocardiographic parameters—including LVEF, GLS, PWT—differ significantly between CA patients and healthy controls. In particular, LVEF showed strong diagnostic value with relatively low heterogeneity, supporting its utility as a clinically relevant marker. Additionally, ATTR-CA patients showed more advanced wall thickening and greater cardiac dysfunction compared to AL-CA patients, suggesting meaningful structural and functional differences between the subtypes.

Echocardiography's ability to detect these differences highlights its pivotal role in early diagnosis and subtype differentiation. The marked reductions in LVEF and GLS among CA patients can be attributed to differing pathophysiology: AL-CA involves deposition of immunoglobulin light chains, often resulting in diffuse myocardial infiltration, while ATTR-CA is characterized by transthyretin-derived fibrils causing pronounced hypertrophy and diastolic dysfunction (43–46). These findings reflect established knowledge on amyloid pathology and emphasize the capacity of echocardiography to provide pathophysiological insights that inform clinical decision-making.

Interestingly, AL-CA patients demonstrated better systolic function and myocardial

deformation than ATTR-CA patients in this analysis. This may be due to earlier diagnosis in AL-CA, as AL amyloidosis often presents more acutely and leads to earlier medical attention. In contrast, ATTR-CA progresses more insidiously, often resulting in greater myocardial damage by the time of diagnosis. These temporal differences may explain the apparent contradiction with studies reporting more severe outcomes in AL-CA patients, highlighting the importance of considering disease stage in echocardiographic interpretation (46, 47).

Previous research supports the role of echocardiography in detecting CA-related myocardial involvement and distinguishing it from other cardiomyopathies (48, 49). This study builds on prior work by directly comparing echocardiographic parameters between CA subtypes and healthy individuals. Consistent with prior findings, key markers such as LVEF and GLS emerged as reliable indicators of myocardial dysfunction. PWT also proved to be a valuable structural marker, differentiating CA from hypertrophic cardiomyopathy and hypertensive heart disease (50). Notably, while amyloid cardiomyopathy often preserves end-systolic volume (ESV), it manifests through myocardial thickening and dysfunction—further reinforcing the diagnostic importance of wall thickness and functional parameters (49, 51).

Contrary to some reports suggesting AL-CA has more severe clinical consequences (52), this analysis found that ATTR-CA patients had worse systolic function and greater structural abnormalities. This discrepancy may stem from variation in patient populations, inclusion criteria, or disease stages across studies (47). It is also important to consider subtype heterogeneity within ATTR-CA (53). For instance, mutations such

as V112I are associated with more severe cardiac dysfunction (54), while V30M subtype expression varies by phenotype—type A presenting with more advanced cardiomyopathy and type B with milder cardiac involvement (55).

Clinically, these findings support the use of echocardiographic parameters for early identification and subtype differentiation in CA. Parameters such as LVEF and GLS can assist in recognizing CA before the onset of overt heart failure, allowing for earlier interventions. Moreover, echocardiographic differences between AL-CA and ATTR-CA may help guide tailored treatment strategies—such as chemotherapy for AL-CA or TTR stabilizers for ATTR-CA—by providing insights into disease burden and progression. As the understanding of amyloidosis evolves, echocardiography may also help monitor therapeutic response and disease trajectory.

This study also offers theoretical contributions by reinforcing distinct pathophysiological mechanisms underlying the two CA subtypes. The systematic metaanalytic approach provides a high-level synthesis of existing evidence, supporting the potential for echocardiography to serve not only as a diagnostic modality but also as a surrogate marker of disease severity.

Nevertheless, some limitations must be acknowledged. The relatively small number of included studies, along with variation in echocardiographic techniques and patient selection criteria, introduces heterogeneity that may affect generalizability. The predominance of early-stage AL-CA patients in the analyzed cohorts may underrepresent the full disease spectrum. Moreover, as most included studies were observational and cross-sectional, causal relationships cannot be established. Potential

confounding variables and selection bias may also influence the findings.

Future research should expand on this foundation by incorporating longitudinal data to assess changes in echocardiographic parameters over time. Larger, more diverse cohorts including late-stage patients will help clarify how echocardiographic features evolve with disease progression. Standardized echocardiographic protocols for CA assessment are also needed to enhance reproducibility and clinical application. Finally, advanced imaging modalities such as 3D echocardiography and novel strain imaging techniques may offer additional diagnostic and prognostic value.

Conclusion

This meta-analysis confirms the value of echocardiography in diagnosing and differentiating cardiac amyloidosis, highlighting LVEF and GLS as key markers and revealing distinct structural and functional patterns between AL-CA and ATTR-CA subtypes.

Disclosure

The authors have no conflicts of interest to disclose.

Funding

This study was supported by the educational research project of Nanjing Medical University (2023YJS-LX011 and 2023YJS-LX012), National Natural Science Foundation of China (82102073 and 82203216), Natural Science Foundation of Jiangsu Province (BK20220724) and the Postdoctoral Research Fund of Nanjing Municipality(2024BHS209).

Acknowledgements

We thank the study patients and investigators and the sponsors for their contributions to data collection and analysis, assistance with statistical analysis, or critical review of the manuscript. We thank figdraw for providing for us to draw pictures.

Reference

 Wechalekar AD, Gillmore JD, Hawkins PN. Systemic amyloidosis. Lancet. 2016;387(10038):2641-54.

 González-López E, Gagliardi C, Dominguez F, Quarta CC, de Haro-del Moral FJ, Milandri A, et al. Clinical characteristics of wild-type transthyretin cardiac amyloidosis: disproving myths. Eur Heart J. 2017;38(24):1895-904.

 Ravichandran S, Lachmann HJ, Wechalekar AD. Epidemiologic and Survival Trends in Amyloidosis, 1987-2019. N Engl J Med. 2020;382(16):1567-8.

4. Martinez-Naharro A, Baksi AJ, Hawkins PN, Fontana M. Diagnostic imaging of cardiac amyloidosis. Nat Rev Cardiol. 2020;17(7):413-26.

5. Sipe JD, Benson MD, Buxbaum JN, Ikeda S, Merlini G, Saraiva MJ, et al. Nomenclature 2014: Amyloid fibril proteins and clinical classification of the amyloidosis. Amyloid. 2014;21(4):221-4.

 Lane T, Fontana M, Martinez-Naharro A, Quarta CC, Whelan CJ, Petrie A, et al. Natural History, Quality of Life, and Outcome in Cardiac Transthyretin Amyloidosis. Circulation. 2019;140(1):16-26.

Merlini G, Palladini G. Light chain amyloidosis: the heart of the problem.
 Haematologica. 2013;98(10):1492-5.

8. Ruberg FL, Berk JL. Transthyretin (TTR) cardiac amyloidosis. Circulation.

2012;126(10):1286-300.

9. Merlo M, Pagura L, Porcari A, Cameli M, Vergaro G, Musumeci B, et al. Unmasking the prevalence of amyloid cardiomyopathy in the real world: results from Phase 2 of the AC-TIVE study, an Italian nationwide survey. Eur J Heart Fail. 2022;24(8):1377-86.

10. Chacko L, Martone R, Bandera F, Lane T, Martinez-Naharro A, Boldrini M, et al. Echocardiographic phenotype and prognosis in transthyretin cardiac amyloidosis. Eur Heart J. 2020;41(14):1439-47.

11. Knight DS, Zumbo G, Barcella W, Steeden JA, Muthurangu V, Martinez-Naharro A, et al. Cardiac Structural and Functional Consequences of Amyloid Deposition by Cardiac Magnetic Resonance and Echocardiography and Their Prognostic Roles. JACC Cardiovasc Imaging. 2019;12(5):823-33.

Falk RH. Diagnosis and management of the cardiac amyloidoses. Circulation.
 2005;112(13):2047-60.

 Rapezzi C, Aimo A, Serenelli M, Barison A, Vergaro G, Passino C, et al. Critical Comparison of Documents From Scientific Societies on Cardiac Amyloidosis: JACC State-of-the-Art Review. J Am Coll Cardiol. 2022;79(13):1288-303.

14. Moher D, Liberati A, Tetzlaff J, Altman DG. Preferred reporting items for systematic reviews and meta-analyses: the PRISMA Statement. Open Med. 2009;3(3):e123-30.

15. Egger M, Davey Smith G, Schneider M, Minder C. Bias in meta-analysis detected by a simple, graphical test. Bmj. 1997;315(7109):629-34. 16. Yu ZH, Wu BF, Zhou YJ, Yan H, Zhu JH. [Evaluation of strain indexes and prognosis of patients with cardiac amyloidosis with preserved LVEF by three-dimensional speckle tracking imaging]. Zhonghua Yi Xue Za Zhi. 2018;98(47):3842-7.
17. Vitarelli A, Lai S, Petrucci MT, Gaudio C, Capotosto L, Mangieri E, et al. Biventricular assessment of light-chain amyloidosis using 3D speckle tracking echocardiography: Differentiation from other forms of myocardial hypertrophy. Int J Cardiol. 2018; 271:371-7.

18. Slostad B, Appadurai V, Narang A, Hale S, Lehrer S, Kline A, et al. Novel echocardiographic pixel intensity quantification method for differentiating transthyretin cardiac amyloidosis from light chain cardiac amyloidosis and other phenocopies. Eur Heart J Cardiovasc Imaging. 2024;25(11):1601-11.

19. Slivnick JA, Singulane C, Sun D, Eshun D, Narang A, Mazzone S, et al. Preservation of Circumferential and Radial Left Ventricular Function as a Mitigating Mechanism for Impaired Longitudinal Strain in Early Cardiac Amyloidosis. J Am Soc Echocardiogr. 2023;36(12):1290-301.

20. Singulane C, Sun D, Hu Z, Lee L, Sarswat N, Emami Neyestanak M, et al. Defining echocardiographic predictors of outcome in cardiac amyloidosis by subtype. Curr Probl Cardiol. 2024;49(9):102729.

21. Schiano-Lomoriello V, Galderisi M, Mele D, Esposito R, Cerciello G, Buonauro A, et al. Longitudinal strain of left ventricular basal segments and E/e' ratio differentiate primary cardiac amyloidosis at presentation from hypertensive hypertrophy: an automated function imaging study. Echocardiography. 2016;33(9):1335-43.

22. Saijo Y, Yamada H, Yamaguchi N, Nishio S, Zheng R, Takahashi T, et al. Diagnostic Utility of Relative Apical Sparing Index in Cardiac Amyloidosis Subtypes: A Comparative Study of Immunoglobulin Light Chain and Transthyretin Amyloid Cardiomyopathy. Echocardiography. 2025;42(2):e70087.

23. Saijo Y, Wang TKM, Chan N, Sperry BW, Phelan D, Desai MY, et al. Post-systolic shortening index by echocardiography evaluation of dyssynchrony in the non-dilated and hypertrophied left ventricle. PLoS One. 2022;17(8):e0273419.

24. Nochioka K, Quarta CC, Claggett B, Roca GQ, Rapezzi C, Falk RH, et al. Left atrial structure and function in cardiac amyloidosis. Eur Heart J Cardiovasc Imaging. 2017;18(10):1128-37.

25. Nemes A, Rácz G, Kormányos Á, Földeák D, Borbényi Z. The tricuspid annulus in amyloidosis with cardiac involvement: Detailed analysis from the three-dimensional speckle tracking echocardiographic MAGYAR-Path Study. Int J Cardiol Heart Vasc. 2022;40:101026.

26. Mori M, An Y, Katayama O, Kitagawa T, Sasaki Y, Onaka T, et al. Clinical and echocardiographic characteristics for differentiating between transthyretin-related and light-chain cardiac amyloidoses. Ann Hematol. 2015;94(11):1885-90.

27. Monte IP, Faro DC, Trimarchi G, de Gaetano F, Campisi M, Losi V, et al. Left Atrial Strain Imaging by Speckle Tracking Echocardiography: The Supportive Diagnostic Value in Cardiac Amyloidosis and Hypertrophic Cardiomyopathy. J Cardiovasc Dev Dis. 2023;10(6). 28. Moñivas Palomero V, Durante-Lopez A, Sanabria MT, Cubero JS, González-Mirelis J, Lopez-Ibor JV, et al. Role of Right Ventricular Strain Measured by Two-Dimensional Echocardiography in the Diagnosis of Cardiac Amyloidosis. J Am Soc Echocardiogr. 2019;32(7):845-53.e1.

 Lo Q, Haluska B, Chia EM, Lin MW, Richards D, Marwick T, et al. Alterations in regional myocardial deformation assessed by strain imaging in cardiac amyloidosis.
 Echocardiography. 2016;33(12):1844-53.

30. Kyrouac D, Schiffer W, Lennep B, Fergestrom N, Zhang KW, Gorcsan J, 3rd, et al. Echocardiographic and clinical predictors of cardiac amyloidosis: limitations of apical sparing. ESC Heart Fail. 2022;9(1):385-97.

 Jiang Z, Zhuang S, Tang M, Tian Z, Zhang S. Diagnostic Value of the Voltage-to-Mass Ratio in Biopsy-Proven Cardiac Amyloidosis. Ann Noninvasive Electrocardiol. 2024;29(6):e70026.

32. Itzhaki Ben Zadok O, Vaturi M, Vaxman I, Iakobishvili Z, Rhurman-Shahar N, Kornowski R, et al. Differences in the characteristics and contemporary cardiac outcomes of patients with light-chain versus transthyretin cardiac amyloidosis. PLoS One. 2021;16(8):e0255487.

33. Iio C, Inoue K, Nishimura K, Fujii A, Nagai T, Suzuki J, et al. Characteristics of Left Atrial Deformation Parameters and Their Prognostic Impact in Patients with Pathological Left Ventricular Hypertrophy: Analysis by Speckle Tracking Echocardiography. Echocardiography. 2015;32(12):1821-30. 34. Huang PN, Liu YN, Cheng XQ, Liu HY, Zhang J, Li L, et al. Relative apical sparing obtained with speckle tracking echocardiography is not a sensitive parameter for diagnosing light-chain cardiac amyloidosis. Quant Imaging Med Surg.
2024;14(3):2357-69.

35. Földeák D, Kormányos Á, Domsik P, Kalapos A, Piros G, Ambrus N, et al. Left atrial dysfunction in light-chain cardiac amyloidosis and hypertrophic cardiomyopathy - A comparative three-dimensional speckle-tracking echocardiographic analysis from the MAGYAR-Path Study. Rev Port Cardiol. 2017;36(12):905-13.

36. Fine NM, White JA, Jimenez-Zepeda V, Howlett JG. Determinants and Prognostic Significance of Serial Right Heart Function Changes in Patients With Cardiac Amyloidosis. Can J Cardiol. 2020;36(3):432-40.

37. Ferkh A, Geenty P, Stefani L, Emerson P, Pham J, Byth K, et al. Diagnostic and prognostic value of the left atrial myopathy evaluation in cardiac amyloidosis using echocardiography. ESC heart failure. 2024;11(6):4139-47.

38. Cotella J, Randazzo M, Maurer MS, Helmke S, Scherrer-Crosbie M, Soltani M, et al. Limitations of apical sparing pattern in cardiac amyloidosis: a multicentre echocardiographic study. European Heart Journal - Cardiovascular Imaging. 2024;25(6):754-61.

39. Cappelli F, Baldasseroni S, Bergesio F, Perlini S, Salinaro F, Padeletti L, et al. Echocardiographic and biohumoral characteristics in patients with AL and TTR amyloidosis at diagnosis. Clin Cardiol. 2015;38(2):69-75. 40. Bogunovic N, Farr M, Pirl L, Piper C, Rudolph V, Roder F. Multi-parametric speckle tracking analyses to characterize cardiac amyloidosis: a comparative study of systolic left ventricular longitudinal myocardial mechanics. Heart Vessels.

2022;37(9):1526-40.

41. Aimo A, Fabiani I, Giannoni A, Mandoli GE, Pastore MC, Vergaro G, et al. Multi-chamber speckle tracking imaging and diagnostic value of left atrial strain in cardiac amyloidosis. Eur Heart J Cardiovasc Imaging. 2022;24(1):130-41.

42. Quarta CC, Solomon SD, Uraizee I, Kruger J, Longhi S, Ferlito M, et al. Left ventricular structure and function in transthyretin-related versus light-chain cardiac amyloidosis. Circulation. 2014;129(18):1840-9.

43. Bloom MW, Gorevic PD. Cardiac Amyloidosis. Annals of internal medicine. 2023;176(3):Itc33-itc48.

44. Fontana M, Banypersad SM, Treibel TA, Abdel-Gadir A, Maestrini V, Lane T, et al. Differential Myocyte Responses in Patients with Cardiac Transthyretin Amyloidosis and Light-Chain Amyloidosis: A Cardiac MR Imaging Study. Radiology. 2015;277(2):388-97.

45. Ruberg FL, Maurer MS. Cardiac Amyloidosis Due to Transthyretin Protein: A Review. Jama. 2024;331(9):778-91.

46. Griffin JM, Rosenblum H, Maurer MS. Pathophysiology and Therapeutic Approaches to Cardiac Amyloidosis. Circulation research. 2021;128(10):1554-75.

47. Gertz MA. Immunoglobulin light chain amyloidosis: 2024 update on diagnosis, prognosis, and treatment. American journal of hematology. 2024;99(2):309-24.

48. Liang S, Liu Z, Li Q, He W, Huang H. Advance of echocardiography in cardiac amyloidosis. Heart failure reviews. 2023;28(6):1345-56.

49. Ioannou A, Patel RK, Razvi Y, Porcari A, Sinagra G, Venneri L, et al. Impact of Earlier Diagnosis in Cardiac ATTR Amyloidosis Over the Course of 20 Years. Circulation. 2022;146(22):1657-70.

50. Ferkh A, Geenty P, Stefani L, Emerson P, Pham J, Byth K, et al. Diagnostic and prognostic value of the left atrial myopathy evaluation in cardiac amyloidosis using echocardiography. ESC heart failure. 2024;11(6):4139-47.

51. Drachman B, Damy T, Hanna M, Wang R, Angeli FS, Garcia-Pavia P. Long-term tafamidis efficacy in patients with transthyretin amyloid cardiomyopathy by baseline left ventricular ejection fraction. Eur J Heart Fail. 2024;26(9):2038-46.

52. Falk RH, Quarta CC. Echocardiography in cardiac amyloidosis. Heart failure reviews. 2015;20(2):125-31.

53. Castaño A, Drachman BM, Judge D, Maurer MS. Natural history and therapy of TTR-cardiac amyloidosis: emerging disease-modifying therapies from organ transplantation to stabilizer and silencer drugs. Heart Failure Reviews. 2015;20(2):163-78.

54. Givens RC, Russo C, Green P, Maurer MS. Comparison of cardiac amyloidosis due to wild-type and V122I transthyretin in older adults referred to an academic medical center. Aging health. 2013;9(2):229-35.

55. Ihse E, Ybo A, Suhr O, Lindqvist P, Backman C, Westermark P. Amyloid fibril composition is related to the phenotype of hereditary transthyretin V30M amyloidosis.

J Pathol. 2008;216(2):253-61.

Figure Legends

Figure 1. PRISMA flowchart.

Figure 2. Quality assessment of the included studies. A systematic evaluation of bias risk across the selected studies, assessed using the Cochrane Collaboration's tool.

Figure 3. Forest plots (A, B) and funnel plots (C, D) illustrating the differences in LVEF (A, C) and GLS (B, D) between CA patients and healthy controls.

Figure 4. Forest plots (A, B, C) and funnel plots (D, E, F) depicting the differences in E/A (A, D), E/e' (B, E), and LAVI (C, F) in the comparison between CA patients and healthy controls.

Figure 5. Forest plots (A, B, C) and funnel plots (D, E, F) showing the differences in PWT (A, D), IVSD (B, E), and ESV (C, F) between CA patients and healthy controls. **Figure 6.** Forest plots (A, B, C) and funnel plots (D, E, F) illustrating the differences in GLS (A, D), LVEF (B, E), and TAPSE (C, F) between AL-CA and ATTR-CA patients. **Figure 7.** Forest plots (A, B) and funnel plots (C, D) demonstrating the differences in IVSD (A, C) and PWT (B, D) between AL-CA and ATTR-CA patients, highlighting structural variations between the two subtypes.

| First author/s, year | Study design | Country of origin | Echocardiographic device | Number of patients with CA and control group | Mean age of patients with CA and control group | Kinds of CA | Main echocardiographic findings |
|---------------------------|--------------|-------------------|-------------------------------|---|---|-------------|--|
| Queenie et al, 2016 | M, R | Australia | Vivid 7 GE, iE33 Philips | 46 / 46 | 60±12/59±13 | AL, ATTR | LV-GLS, GCS, E/e', LVMI, RWT |
| Huang <i>et al</i> , 2024 | S, R | China | vivid E9 or E95 ultrasound | 63 / 33 | 59±7 / 54±11 | AL | LVEF, LAVI, E/c', PWT |
| Vincenzo et al, 2016 | S, P | America | Vivid 7 ultra- sound scanner | 33 / 30 | 62±11.9 / 57.7±11.8 | AL | LVEF, LV-GLS, E/e', LVMI, PWT, LAVI |
| Vanessa et al, 2019 | S, P | America | iE33 ultrasound system | 47 / 24 | $63 \pm 11 / 61 \pm 13$ | AL | LVEF, LV-GLS, LAVI |
| Juan et al, 2024 | M, R | 4 countries | Philips or GE | 544 / 174 | $73 \pm 11 / 74 \pm 12$ | AL, ATTR | LVEF, LV-GLS, E/e', LVMI, PWT, LAVI |
| Yoshihito et al, 2022 | S, P | America | GE Vivid7 or Vivid9 | 18 / 16 | $71 \pm 9 / 43 \pm 18$ | NA | LVEF, LAVI, E/e', LV-GLS, EDV, ESV |
| Nikola et al, 2022 | R | NA | Vivid E9, GE | 59 / 150 | $72.5 \pm 10.2 \ / \ 33.8 \pm 11.5$ | AL, ATTR | LVEF, LVDD, E/e', EDV, ESV, LVMI, LAVI |

Table 1. Baseline characteristics among studies with CA and control patients.

| Douglas et al, 2021 | S, R | America | Vivid E95 | 71 / 29 | 53.2 (14.2) / 67.9 (11.7) | NA | LVEF, GLS |
|--------------------------|------|---------|------------------|-----------|--------------------------------------|----------|-------------------------------------|
| Antonio et al, 2018 | S, P | NA | Vivid E9 | 23 / 23 | $62.1 \pm 10.6 \: / \: 59.1 \pm 9.5$ | AL | LVEF, LVMI, LV-GLS |
| Attila et al, 2022 | R | Japan | 3D-STE | 27 / 20 | 62.7±9.1 / 59.3±3.8 | AL, ATTR | LVEF, EDV, ESV, E/A, LVDD |
| Alberto et al, 2022 | S, R | Italy | EchoPAC 12.0, GE | 261 / 162 | 78 (72–83) / 79 (74–84) | AL, ATTR | LVEF, LVMI, RWT, E/e', LAVI, LV-GLS |
| Kotaro et al, 2017 | M, R | America | Vivid 7 | 124 / 20 | $64.1 \pm 11.9 / 66.5 \pm 5.0$ | AL, ATTR | LV-GLS, E/e', E/A, LAVI |
| Jeremy et al, 2023 | M, R | America | iE33 | 67 / 45 | $71 \pm 13 \ / \ 68 \pm 5$ | AL, ATTR | PWT, GLS, LVEF, E/e', LVMI |
| Jiang et al, 2024 | S, R | China | NA | 213 / 181 | 58 (49, 64)/48 (43, 54) | NA | PWT, LVEF, E/A |
| Ines et al, 2023 | S, R | NA | E6-GE | 33 / 33 | 68 (62.5–77.5) / 58 (53–65) | ATTR | LVEF, LVMI, E/e', LAVI, GLS |
| Yu et al, 2018 | S, P | China | 3D-STI | 32 / 16 | 63±7 / 53±14 | NA | GLS, E/A |
| Dóra <i>et al</i> , 2017 | R | NA | 3D-STE | 16/16 | 64.0±9.6 /58.2±7.2 | AL | GLS, E/A, LVEF, GCS |
| Chiharuko et al, 2015 | S, R | Japan | Vivid 7 and E9 | 15 /20 | $62 \pm 14 \ / \ 58 \pm 7$ | NA | LAVI, PWT, LVEF, LVMI, E/A, E/e' |

Values are presented as median (interquartile range) or mean ± standard deviation. M, multicentre; S, single centre; P, prospective; R, retrospective; NA, not available; CA, cardiac amyloidosis; AL, light chain; ATTR, amyloid transthyretin; LVEF, left ventricular ejection fraction; LV-GLS, left ventricular-global longitudinal strain; LVMI, left Ventricular Mass Index; LAVI, left Atrial Volume Index; PWT, posterior wall thickness; RWT, relative Wall Thickness; EDV, end diastolic volume; ESV, end systolic volume; 3D-STE, three-dimensional speckle-tracking echocardiography; 3D-STI, three-dimensional speckle-tracking imaging.

| First author/s, year | Study design | Country of origin | Echocardiographic device | Number of patients with AL and ATTR cardiac amyloidosis | Mean age of patients with AL and ATTR cardiac amyloidosis | Main echocardiographic findings |
|------------------------------|--------------|----------------------|--|---|---|----------------------------------|
| Aaisha et al, | M, P | Australia | GE EchoPAC Version | 86 / 86 | 62 (54–72) / 74 (65–80) | LVEF, RWT, TAPSE, LV-GLS |
| 2024 | | | 204 | | | |
| Yoshihito et al, 2025 | R | Japan | E9 and E95 | 10 / 25 | $65 \pm 11 \ / \ 78 \pm 8$ | PWT, IVSD, LVEF |
| Cristiane et al, 2024 | S, P | NA | iE33 or EPIQ <u>ultrasound</u> <u>imaging</u> systems | 89 / 131 | 64 (58, 70) / 79 (74, 83) | GLS, PWT, RWT, TAPSE, IVSD, LVEF |
| Brody <i>et al</i> , 2024 | S, R | America | Philips, GE, and Siemens | 32 / 53 | $58 \pm 10 \ / \ 78 \pm 8$ | GLS, PWT, RWT, IVSD, LVEF |
| Alberto et al, 2022 | M, R | Australia | TomTec-Arena version 4.6 | 117 / 144 | 73 (65–78) / 82 (76–85) | GLS, PWT, RWT, TAPSE, IVSD, LVEF |
| Osnat <i>et al</i> , 2021 | S, R | Israel | NA | 31/36 | 65 (60, 71) / 80 (70, 85) | PWT, RWT, TAPSE, LVEF |
| Nowell et al, 2020 | S, R | NA | iE33 | 36 / 57 | $63 \pm 11 \ / \ 74 \pm 8$ | PWT, TAPSE, IVSD, LVEF |
| Minako et al, 2015 | S, R | Japan | Vivid 7 System | 18 / 28 | $66 \pm 8 \ / \ 78 \pm 6$ | IVSD, PWT |
| Francesco et al, 2015 | S, R | Italy | Vivid 7 System | 45 / 48 | $68.2\pm10.2~/~75.8\pm9.7$ | PWT, IVSD, LVEF, TAPSE |

Table 2. Baseline characteristics among studies with immunoglobulin light-chain amyloidosis (AL-CA) and transthyretin amyloidosis (ATTR-CA).

Values are presented as median (interquartile range) or mean ± standard deviation. CA, cardiac amyloidosis; AL, light chain; ATTR, amyloid transthyretin; LVEF, left ventricular ejection fraction; LV-GLS, left ventricularglobal longitudinal strain; IVSD, internal ventricular septal diameter ; TAPSE, tricuspid annular systolic excursion; PWT, posterior wall thickness; RWT, relative Wall Thickness; M, multicentre; S, single centre; P, prospective; R, retrospective; NA, not available.

Word count

- 1. Title: word = 12
- 2. Abstract: word = 233
- 3. Main text: word = 2616
- 4. References: word = 1603
- 5. Figure legends: word = 193
- 6. Tables: word = 877
- 7. Total word count = 5534

Table 1. Baseline characteristics among studies with CA and control patients.

| First author/s, year | Study design | Country of origin | Echocardiographic device | Number of patients with CA and control group | Mean age of patients with CA and control group | Kinds of CA | Main echocardiographic findings |
|---------------------------|--------------|-------------------|-------------------------------|---|---|-------------|--|
| Queenie et al, 2016 | M, R | Australia | Vivid 7 GE, iE33 Philips | 46 / 46 | 60±12 /59±13 | AL, ATTR | LV-GLS, GCS, E/e', LVMI, RWT |
| Huang <i>et al</i> , 2024 | S, R | China | vivid E9 or E95 ultrasound | 63 / 33 | 59±7 / 54±11 | AL | LVEF, LAVI, E/e', PWT |
| Vincenzo et al, 2016 | S, P | America | Vivid 7 ultra- sound | 33 / 30 | 62±11.9 / 57.7±11.8 | AL | LVEF, LV-GLS, E/e', LVMI, PWT, LAVI |
| | | | scanner | | | | |
| Vanessa et al, 2019 | S, P | America | iE33 ultrasound system | 47 / 24 | $63 \pm 11 \ / \ 61 \pm 13$ | AL | LVEF, LV-GLS, LAVI |
| Juan <i>et al</i> , 2024 | M, R | 4 countries | Philips or GE | 544 / 174 | $73 \pm 11 / 74 \pm 12$ | AL, ATTR | LVEF, LV-GLS, E/e', LVMI, PWT, LAVI |
| Yoshihito et al, 2022 | S, P | America | GE Vivid7 or Vivid9 | 18 / 16 | $71 \pm 9 / 43 \pm 18$ | NA | LVEF, LAVI, E/e', LV-GLS, EDV, ESV |
| Nikola <i>et al,</i> 2022 | R | NA | Vivid E9, GE | 59 / 150 | $72.5 \pm 10.2 \ / \ 33.8 \pm 11.5$ | AL, ATTR | LVEF, LVDD, E/e', EDV, ESV, LVMI, LAVI |
| Douglas et al, 2021 | S, R | America | Vivid E95 | 71 / 29 | 53.2 (14.2) / 67.9 (11.7) | NA | LVEF, GLS |

| Antonio et al, 2018 | S, P | NA | Vivid E9 | 23 / 23 | $62.1 \pm 10.6 \ / \ 59.1 \pm 9.5$ | AL | LVEF, LVMI, LV-GLS |
|----------------------------|------|---------|------------------|-----------|------------------------------------|----------|-------------------------------------|
| Attila <i>et al</i> , 2022 | R | Japan | 3D-STE | 27 / 20 | 62.7±9.1 / 59.3±3.8 | AL, ATTR | LVEF, EDV, ESV, E/A, LVDD |
| Alberto et al, 2022 | S, R | Italy | EchoPAC 12.0, GE | 261 / 162 | 78 (72–83) / 79 (74–84) | AL, ATTR | LVEF, LVMI, RWT, E/e', LAVI, LV-GLS |
| Kotaro et al, 2017 | M, R | America | Vivid 7 | 124 / 20 | $64.1 \pm 11.9 / 66.5 \pm 5.0$ | AL, ATTR | LV-GLS, E/e', E/A, LAVI |
| Jeremy et al, 2023 | M, R | America | iE33 | 67 / 45 | $71 \pm 13 \ / \ 68 \pm 5$ | AL, ATTR | PWT, GLS, LVEF, E/e', LVMI |
| Jiang et al, 2024 | S, R | China | NA | 213 / 181 | 58 (49, 64)/48 (43, 54) | NA | PWT, LVEF, E/A |
| Ines <i>et al</i> , 2023 | S, R | NA | E6-GE | 33 / 33 | 68 (62.5–77.5) / 58 (53–65) | ATTR | LVEF, LVMI, E/e', LAVI, GLS |
| Yu et al, 2018 | S, P | China | 3D-STI | 32 / 16 | 63±7 / 53±14 | NA | GLS, E/A |
| Dóra <i>et al</i> , 2017 | R | NA | 3D-STE | 16/16 | 64.0±9.6 /58.2±7.2 | AL | GLS, E/A, LVEF, GCS |
| Chiharuko et al, 2015 | S, R | Japan | Vivid 7 and E9 | 15 /20 | $62 \pm 14 \ / \ 58 \pm 7$ | NA | LAVI, PWT, LVEF, LVMI, E/A, E/e' |

Values are presented as median (interquartile range) or mean ± standard deviation. M, multicentre; S, single centre; P, prospective; R, retrospective; NA, not available; CA, cardiac amyloidosis; AL, light chain; ATTR, amyloid transthyretin; LVEF, left ventricular ejection fraction; LV-GLS, left ventricular-global longitudinal strain; LVMI, left Ventricular Mass Index; LAVI, left Atrial Volume Index; PWT, posterior wall thickness; RWT, relative Wall Thickness; EDV, end diastolic volume; ESV, end systolic volume; 3D-STE, three-dimensional speckle-tracking echocardiography; 3D-STI, three-dimensional speckle-tracking imaging.

| First author/s, year | Study design | Country of origin | Echocardiographic device | Number of patients with AL and ATTR cardiac amyloidosis | Mean age of patients with AL and ATTR cardiac amyloidosis | Main echocardiographic findings |
|-----------------------|--------------|----------------------|--------------------------------|---|---|----------------------------------|
| Aaisha et al, | М, Р | Australia | GE EchoPAC Version | 86 / 86 | 62 (54–72) / 74 (65–80) | LVEF, RWT, TAPSE, LV-GLS |
| 2024 | | | 204 | | | |
| Yoshihito et al, 2025 | R | Japan | E9 and E95 | 10 / 25 | $65 \pm 11 \; / \; 78 \pm 8$ | PWT, IVSD, LVEF |
| | S, P | NA | iE33 or EPIQ <u>ultrasound</u> | 89 / 131 | 64 (58, 70) / 79 (74, 83) | GLS, PWT, RWT, TAPSE, IVSD, LVEF |
| Cristiane et al, 2024 | | | imaging systems | | | |
| Brody et al, | S, R | America | Philips, GE, and | 32 / 53 | $58 \pm 10 \; / \; 78 \pm 8$ | GLS, PWT, RWT, IVSD, LVEF |
| 2024 | | | Siemens | | | |
| | M, R | Australia | TomTec-Arena | 117 /144 | 73 (65–78) / 82 (76–85) | GLS, PWT, RWT, TAPSE, IVSD, LVEF |
| Alberto et al, 2022 | | | version 4.6 | | | |
| Osnat <i>et al</i> , | S, R | Israel | NA | 31 / 36 | 65 (60, 71) / 80 (70, 85) | PWT, RWT, TAPSE, LVEF |
| 2021 | | | | | | |
| Nowell et al, 2020 | S, R | NA | iE33 | 36 / 57 | $63 \pm 11 \ / \ 74 \pm 8$ | PWT, TAPSE, IVSD, LVEF |
| Minako et al, 2015 | S, R | Japan | Vivid 7 System | 18 / 28 | $66 \pm 8 \ / \ 78 \pm 6$ | IVSD, PWT |
| Francesco et al, 2015 | S, R | Italy | Vivid 7 System | 45 / 48 | $68.2\pm10.2~/~75.8\pm9.7$ | PWT, IVSD, LVEF, TAPSE |

Table 2. Baseline characteristics among studies with immunoglobulin light-chain amyloidosis (AL-CA) and transthyretin amyloidosis (ATTR-CA).

Values are presented as median (interquartile range) or mean ± standard deviation. CA, cardiac amyloidosis; AL, light chain; ATTR, amyloid transthyretin; LVEF, left ventricular ejection fraction; LV-GLS, left ventricular global longitudinal strain; IVSD, internal ventricular septal diameter ; TAPSE, tricuspid annular systolic excursion; PWT, posterior wall thickness; RWT, relative Wall Thickness; M, multicentre; S, single centre; P, prospective; R, retrospective; NA, not available.





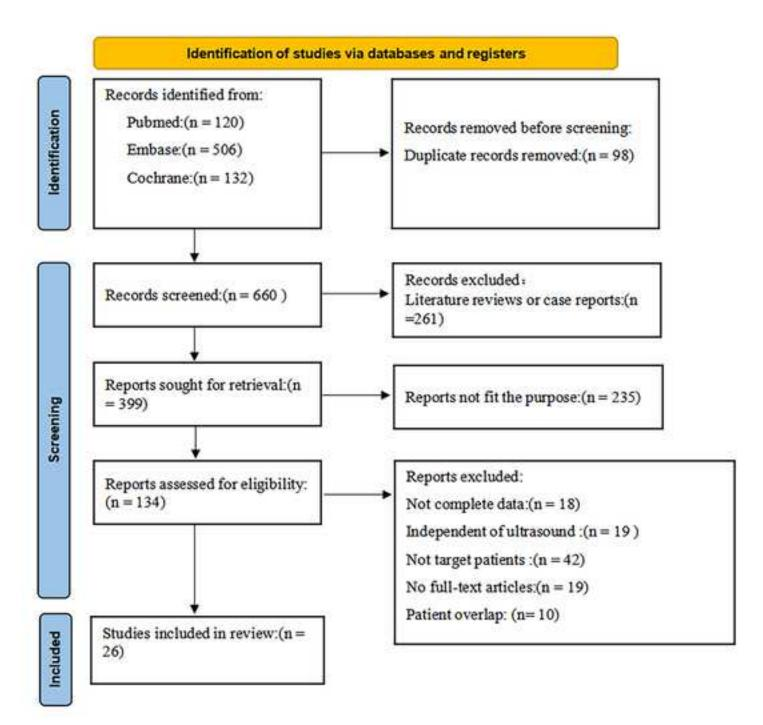

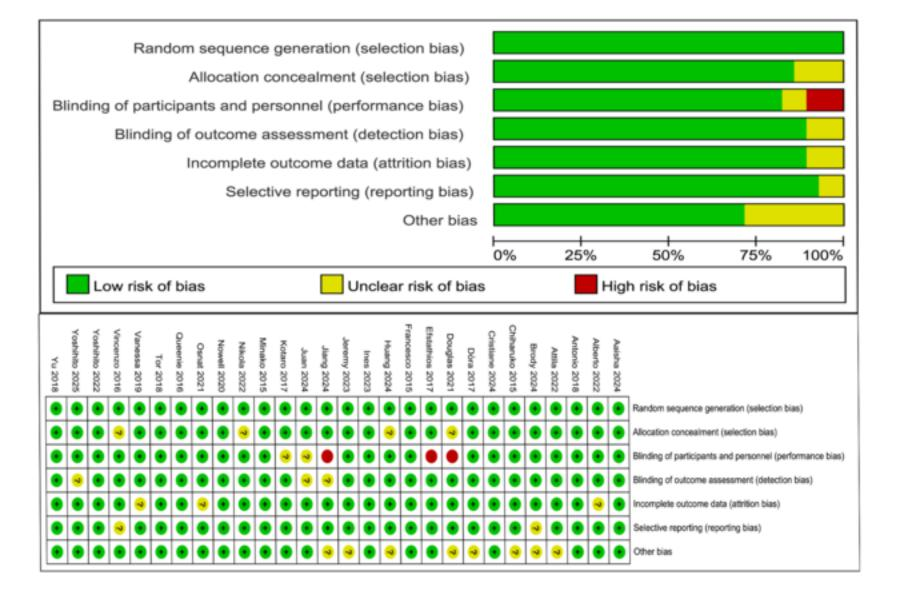

A

| | Healt | h Con | trol | | CA | | | Mean Difference | | Mean D | ofference |
|-------------------------|--------|--------|--------|-------|-------|-------|--------|----------------------|-----|----------------------|-----------|
| Study or Subgroup | Mean | \$D | Total | Mean | SD | Total | Weight | IV, Fixed, 95% CI | 2 | IV, Fixe | d, 95% Cl |
| Bogunovic ,2022 | 63 | 5 | 150 | 52 | 11 | 59 | 16.6% | 11.00 [8.08, 13.92] | 6 | | |
| Foldeak,2017 | 65.8 | 4.9 | 16 | 61.3 | 12.3 | 16 | 3.4% | 4.50 [-1.99, 10.99] | | - | |
| Huang,2024 | 64 | 5.4 | 33 | 52 | 11 | 63 | 13.1% | 12.00 [8.72, 15.28] | | | |
| lio,2015 | 64 | 5 | 20 | 55 | 10 | 15 | 4.7% | 9.00 [3.49, 14:51] | | | |
| Jiang,2024 | 66.66 | 5.02 | 181 | 56 | 13.12 | 213 | 38.9% | 10.66 [8.75, 12.57] | | | |
| Monte, 2023 | 60 | 5 | 33 | 50.5 | 14 | 33 | 5.5% | 9.50 [4.43, 14.57] | | | |
| Nemes,2022 | 66.9 | 4.8 | 20 | 60.8 | 13.1 | 27 | 4.9% | 6.10 [0.73, 11.47] | | | |
| Palomero,2019 | 64.5 | 4.7 | 24 | 49.9 | 12.2 | 47 | 9.0% | 14.60 [10.64, 18.56] | | | |
| Saijo,2022 | 60 | 5 | 16 | 50 | 12 | 18 | 3.9% | 10.00 [3.94, 16.06] | | | - |
| Total (95% CI) | | | 493 | | | 491 | 100.0% | 10.65 [9.46, 11.84] | | | |
| Heterogeneity: Chi? - | 11.32. | df = 8 | iP = 0 | 181:1 | - 29% | | | 17932124234000035 | - | - 1 | |
| Test for overall effect | | | 10. L | | 1990 | | | | -20 | -10 Health Contro | I CA |



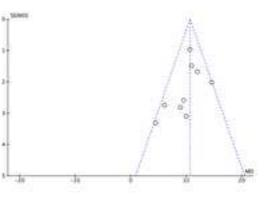

В

| | Healt | h Con | trol | | CA | | | Mean Difference | Mean Difference | stantin |
|---------------------------------|------------|--------|---------|-------|-------|-------|--------|-------------------------|------------------------------------|---------------------------|
| Study or Subgroup | Mean | 5D | Total | Mean | SD | Total | Weight | IV, Fixed, 95% CI | IV, Fixed, 95% CI | 1 |
| Cotella,2024 | -20.6 | 2.7 | 174 | +13.9 | 4.6 | 544 | 47.3% | -6.70 [-7.26, -6.14] | | 0 |
| Foldeak, 2017 | -22.2 | 6.3 | 16 | -11.2 | 8.4 | 16 | 0.6% | -11.00 [-16.14, -5.86] | | 1 |
| Lo.2016 | -16.7 | 3.8 | 46 | -13.9 | 4.1 | 46 | \$.6% | -2.80 [-4.42, -1.18] | | 0 |
| Monte,2023 | -19 | 1.9 | 33 | -12 | 3.3 | 33 | 8.7% | -7.00 [-8.30, -5.70] | | |
| Nochioka,2017 | -19.9 | 2.5 | 20 | -13 | 4.2 | 124 | 8.4% | -6.90 [-8.22, -5.58] | - | PT / 1 \ |
| Saijo.2022 | -21 | 1.4 | 16 | -12.3 | 3.8 | 18 | 4.1% | -8.70 [-10.58, -6.82] | | |
| Schiano .2016 | -19.3 | 2 | 30 | -14.9 | 5.4 | 33 | 3.8% | -4.40 [-6.38, -2.42] | | |
| Slivnick, 2023 | -20.8 | 2.4 | 45 | -10.9 | 3.8 | 67 | 11.1% | -9.90 [-11.05, -8.75] | - | $1 \land 1 \land \Lambda$ |
| Vitarelli,2018 | -20.3 | 2.5 | 23 | -12.8 | 2.3 | 23 | 7.6% | -7.50 [-8.89, -6.11] | - | |
| Yu ,2018 | -21 | 3 | 16 | -15 | 5 | 32 | 2.8% | -6.00 [+8.27, -3.73] | | • / |
| Total (95% CI) | | | 419 | | | 936 | 100.0% | -6.94 [-7.32, -6.56] | | / |
| Heterogeneity: Chi ² | - 64.83.4 | df = 9 | (P < 0. | 00001 | c P.a | 86% | | ADMARK REACTED TRACKAST | | 1 1 1 1 |
| Test for overail effect | t: Z = 35. | 51 (P | < 0.00 | (100 | | | | | -10 -5 0 5 10 Health Control CA | |
| | | | | | | | | | | |

D

С

*

10

20

A

| | Healt | h Con | trol | | CA | | | Mean Difference | Mean Difference |
|-------------------------|--------|--------|---------|-------|-------|-------|--------|----------------------|--------------------------------------|
| Study or Subgroup | Mean | SD | Total | Mean | 50 | Total | Weight | IV, Fixed, 95% CI | IV, Fixed, 95% CI |
| Bogunovic ,2022 | 1.7 | 0.52 | 150 | 2.4 | 1.7 | 59 | 1.9% | -0.70 [-1.14, -0.26] | |
| Cotella,2024 | 1 | 0.35 | 174 | 1.51 | 0.64 | 544 | 66.9% | -0.51 [-0.58, -0.44] | |
| Foldeak,2017 | 1.07 | 0.43 | 16 | 1.8 | 1.01 | 16 | 1.3% | -0.73 [-1.27, -0.19] | |
| Ho.2015 | 1 | 0.3 | 20 | 1.6 | 0.8 | 15 | 2.1% | -0.60 [-1.03, -0.17] | |
| liang.2024 | 1.2 | 0.29 | 180 | 1.72 | 1 | 165 | 14.9% | -0.52 [-0.68, -0.36] | |
| Lo.2016 | 1.1 | 0.4 | 46 | 1.9 | 1.5 | 46 | 1.9% | -0.80 [-1.25, -0.35] | |
| Nemes,2022 | 0.98 | 0.4 | 20 | 1.92 | 1.3 | 27 | 1.4% | -0.94 [-1.46, -0.42] | |
| Nochioka,2017 | 1 | 0.2 | 20 | 1.8 | - 3 | 124 | 9,7% | -0.80 [-1.00, -0.60] | |
| Total (95% CI) | | | 626 | | | 996 | 100.0% | -0.56 [-0.62, -0.50] | • |
| Heterogeneity: Chi2 = | 11.63. | df = 7 | tP = 0. | 115.1 | - 40% | | | | - 1 2 1 de 1 |
| Test for overall effect | Z = 17 | 92 (P | < 0.00 | 001) | | | | | -1 -0.5 0 0.5 1 Health Control CA |



| | Health | Con | trol | | CA | | | Mean Difference | |
|-------------------------|---------|--------|----------------------|---|-------|-------|--------|------------------------|----|
| Study or Subgroup | Mean | SD | Total | Mean | SD | Total | Weight | IV, Fixed, 95% CI | |
| Cotella.2024 | 8.3 | 2.4 | 174 | 17.8 | 7 | 544 | 65.1% | -9.50 [-10.19, -8.81] | |
| Lo.2016 | 8.5 | 2.6 | 46 | 17.8 | 11.4 | 46 | 2.7% | -9.30 [-12.68, -5.92] | _ |
| Monte,2023 | 6.9 | 1.6 | 33 | 16.4 | 7.5 | 33 | 4.5% | -9.50 [-12.12, -6.88] | _ |
| Nochioka,2017 | 7.4 | 2 | 20 | 15.1 | 7.6 | 124 | 12.0% | -7.70 [-9.30, -6.10] | |
| Saijo,2022 | 7.6 | 2.2 | 16 | 18.7 | 10.3 | 18 | 1.3% | -11.10 [-15.98, -6.22] | |
| Schiano .2016 | 7.8 | 1.8 | 30 | 15.3 | 5.6 | 33 | 7.6% | -7.50 [-9.52, -5.48] | |
| Slivnick,2023 | 8.3 | 2.1 | 45 | 19.7 | 8.5 | 67 | 6.8% | -11.40 (-13.53, -9.27) | |
| Total (95% CI) | | | 364 | | | 865 | 100.0% | -9.28 [-9.83, -8.72] | 8 |
| Heterogeneity: Chil + | 11:52.0 | tf = 6 | iP = 0 | 071:12 | - 48% | | | 51462.2032.505.50 | - |
| Test for overall effect | | | 10 m - 1 m - 1 m - 1 | 1. State 1. | 1122 | | | | -1 |
| | | | | | | | | | |







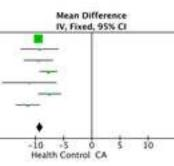

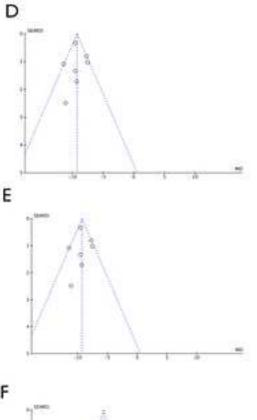

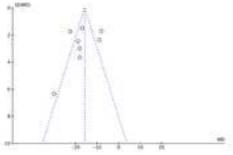

F

| Bogunovic, 2022 22.5 4.6 150 45 13 59 19.9% -22.50 [-25.90] -19.10 Huang,2024 27.6 5.9 33 35.6 10.9 63 20.3% -8.00 [-11.36] -4.64] Monte,2023 25.6 7.7 33 44.6 12 33 9.7% -19.00 [-23.86] -14.14] Nochioka,2017 20.8 4.2 20 37.7 13 124 26.6% -16.90 [-19.84] -13.96] Palomero,2019 25.7 11 24 43.7 13.4 47 6.7% -18.00 [-23.83] -12.17] Saljo,2022 25 4 16 43 15 18 4.4% -18.00 [-23.83] -12.17] Schiano 2016 27.6 5.4 30 36.5 12.3 33 10.8% -8.90 [-13.52] -4.28] | Bogunovic, 2022 22.5 4.6 150 45 13 59 19.9% -22.50 [-25.90] -1 Huang, 2024 27.6 5.9 33 35.6 10.9 63 20.3% -8.00 [-11.36] - Monte, 2023 25.6 7.7 33 44.6 12 33 9.7% -19.00 [-23.86] -1 Nochioka, 2017 20.8 4.2 20 37.7 13 124 26.6% -16.90 [-19.84] -1 Palomero, 2019 25.7 11 24 43.7 13.4 47 6.7% -18.00 [-23.85] -1 Saljo, 2022 25 4 16 43 15 18 4.4% -18.00 [-25.20] -1 Schiano ,2016 27.6 5.4 30 36.5 12.3 33 10.8% -8.90 [-13.52] | The party is a second se |
|---|---|---|
| Huang,2024 27.6 5.9 33 35.6 10.9 63 20.3% -8.00 [-11.36, -4.64] Monte,2023 25.6 7.7 33 44.6 12 33 9.7% -19.00 [-23.86, -14.14] Nochoka,2017 20.8 4.2 20 37.7 13 124 26.6% -16.90 [-19.84, -13.96] Palomero,2019 25.7 11 24 43.7 13.4 47 6.7% -18.00 [-25.20, -10.80] Sajo,2022 25 4 16 43 15 18 4.4% -18.00 [-25.20, -10.80] Schiano,2016 27.6 5.4 30 36.5 12.3 33 10.8% -8.90 [-13.52, -4.28] | Huang,2024 27.6 5.9 33 35.6 10.9 63 20.3% -8.00 [-11.36, - Monte,2023 25.6 7.7 33 44.6 12 33 9.7% -19.00 [-23.86, -1 Nochloka,2017 20.8 4.2 20 37.7 13 124 26.6% -16.90 [-19.84, -1 Palomero,2019 25.7 11 24 43.7 13.4 47 6.7% -18.00 [-25.20, -1 Sajo,2022 25 4 16 43 15 18 4.4% -18.00 [-25.20, -1 Schiano,2016 27.6 5.4 30 36.5 12.3 33 10.8% -8.90 [-13.52, -1 | 1461 |
| Monte,2023 25.6 7.7 33 44.6 12 33 9.7% -19.00 [-23.86, -14.14] Nochioka,2017 20.8 4.2 20 37.7 13 124 26.6% -16.90 [-19.84, -13.96] Palomero,2019 25.7 11 24 43.7 13.4 47 6.7% -18.00 [-23.83, -12.17] Saijo,2022 25 4 16 43 15 18 4.4% -18.00 [-25.20, -10.80] Schiano,2016 27.6 5.4 30 36.5 12.3 33 10.8% -8.90 [-13.52, -4.28] | Monte,2023 25.6 7.7 33 44.6 12 33 9.7% -19.00 [-23.86, -1] Nochioka,2017 20.8 4.2 20 37.7 13 124 26.6% -16.90 [-19.84, -1] Palomero,2019 25.7 11 24 43.7 13.4 47 6.7% -18.00 [-23.83, -1] Saijo,2022 25 4 16 43 15 18 4.4% -18.00 [-25.20, -1] Schiano,2016 27.6 5.4 30 36.5 12.3 33 10.8% -8.90 [-13.52, - | .101 |
| Nochioka,2017 20.8 4.2 20 37.7 13 124 26.6% -16.90 [-19.84, -13.96] Palomero,2019 25.7 11 24 43.7 13.4 47 6.7% -18.00 [-23.83, -12.17] Saljo,2022 25 4 16 43 15 18 4.4% -18.00 [-25.20, -10.80] Schiano,2016 27.6 5.4 30 36.5 12.3 33 10.8% -8.90 [-13.52, -4.28] | Nochioka,2017 20.8 4.2 20 37.7 13 124 26.6% -16.90 [-19.84, -1] Palomero,2019 25.7 11 24 43.7 13.4 47 6.7% -18.00 [-23.83, -1] Saljo,2022 25 4 16 43 15 18 4.4% -18.00 [-25.20, -1] Schlano,2016 27.6 5.4 30 36.5 12.3 33 10.8% -8.90 [-13.52, -1] | 1.64] |
| Palomero, 2019 25.7 11 24 43.7 13.4 47 6.7% -18.00 [-23.83, -12.17] Saljo, 2022 25 4 16 43 15 18 4.4% -18.00 [-23.83, -12.17] Schiano, 2016 27.6 5.4 30 36.5 12.3 33 10.8% -8.90 [-13.52, -4.28] | Palomero, 2019 25.7 11 24 43.7 13.4 47 6.7% -18.00 [-23.83]1 Saljo, 2022 25 4 16 43 15 18 4.4% -18.00 [-23.83]1 Schlano , 2016 27.6 5.4 30 36.5 12.3 33 10.8% -8.90 [-13.52]. | .14] |
| Saljo,2022 25 4 16 43 15 18 4.4% -18.00 [-25.20, -10.80] | Saljo,2022 25 4 16 43 15 18 4.4% -18.00 [-25.20, -1 Schiano ,2016 27.6 5.4 30 36.5 12.3 33 10.8% -8.90 [-13.52, - | .96] |
| Schiano ,2016 27.6 5.4 30 36.5 12.3 33 10.8% -8.90 [-13.52, -4.28] | Schiano 2016 27.6 5.4 30 36.5 12.3 33 10.8% -8.90 [-13.52, - | .17] |
| | | 0.80] |
| Yu ,2018 24 6 20 54 24 15 1.5% -30.00 [-42.43, -17.57] | Yu 2018 24 6 20 54 24 15 1.5% -30.00 (-42.43, -1 | .28] |
| | | .57] |
| Total (95% CI) 326 392 100.0% -15.87 [-17.38, -14.35] | Total (95% CI) 326 392 100.0% -15.87 (-17.38, -1 | 35] |

A D Mean Difference Mean Difference **Health Control** CA Study or Subgroup Mean SD Total Mean SD Total Weight IV, Fixed, 95% CI IV, Fixed, 95% CI Huang,2024 8.7 1.5 33 14 2 63 16.0% -5.30 [-6.01, -4.59] lio,2015 8 2 20 13 15 1.7% -5.00 [-7.21, -2.79] 4 Jiang.2024 7.61 1.07 50.7% -5.30 [-5.70, -4.90] 181 12.91 2.74 213 Lo.2016 9.4 1.9 46 13.3 3.6 46 5.9% -3.90 [-5.08, -2.72] Slivnick.2023 13 2 67 25.7% -5.00 [-5.56, -4.44] 8 1 45 Total (95% CI) 325 404 100.0% -5.14 [-5.42, -4.85] Heterogeneity: Chi² = 5.33, df = 4 (P = 0.25); I² = 25% -41 -2 0 Test for overall effect: Z = 35.37 (P < 0.00001) Health Control CA E В Mean Difference Mean Difference Health Control CA IV, Fixed, 95% CI IV, Fixed, 95% CI Study or Subgroup Меап SD Total Mean SD Total Weight Cotella,2024 8.7 1.4 174 13.2 2.6 \$44 74.4% -4.50 [-4.80, -4.20] Földeak,2017 20 -7.00 [-9.01, -4.99] 8 3 15 3 15 1.7% Lo.2016 1.7 46 13 3.3 -3.40 [-4.47, -2.33] 9.6 46 5.9% Nochieka,2017 20 10 2 16 3 124 6.5% -6.00 [-7.02, -4.98] Slivnick,2023 14 8 2 45 - 30 67 7.9% -6.00 [-6.93, -5.07] Yu ,2018 9.9 2.1 16 14.3 1.8 16 3.7% -4.40 [-5.76, -3.04] 1.5 Total (95% CI) 321 812 100.0% -4.69 [-4.95, -4.43] Heterogeneity: Chi² = 26.32, df = 5 (P < 0.0001); l² = 81% -10 10 -5 0 Test for overall effect: Z = 35.32 (P < 0.00001) Health Control CA F C **Health** control CA Mean Difference Mean Difference IV, Fixed, 95% CI IV, Fixed, 95% Cl Study or Subgroup Mean SD Total Mean SD Total Weight Bogunovic ,2022 34 15 150 31 19 59 21.2% 3.00 [-2.41, 8.41] Földeák_2017 41.1 15.7 16 35.1 6.8 16 8.8% 6.00 [-2.38, 14.38] 10.2015 27 10 20 38 14 15 8.9% -11.00 [-19.33, -2.67] Lo,2016 34.4 9.5 46 38.5 18.6 46 17.0% -4.10 [-10.14, 1.94] Nemes.2022 37 8.6 20 40 17 27 11.25 -3.00 [-10.44, 4.44] Saljo,2022 -6.00 [-16.85, 4.85] 42 13 16 48 19 18 5.3% Schlano .2016 39.4 6.7 30 37.7 12 33 27.5% 1.70 [-3.04. 6.44] Total (95% Ci) -0.70 [-3.19, 1.79] 298 214 100.0% Heterogeneity: Chi³ = 13.61, df = 6 (P = 0.03); I³ = 56% -20-10 10 20 Test for overall effect: Z = 0.55 (P = 0.58) Favours [experimental] Favours [control]

| A | | AL | | | TTR | | | Mean Difference | Mean Difference | D + see |
|--|--------------------|------------|-----------|----------|-----------------|-------|----------|--|--------------------------|---------------------|
| Study or Subgroup | | | Total | | (1) (1) (1) (1) | Total | Weight | IV, Fixed, 95% CI | IV, Fixed, 95% CI | ZIN |
| Aimo.2022 | -13 | 6 | | -12.3 | | 144 | 19.8% | -0.70 [-2.15, 0.75] | | |
| Cappelli,2015 | -10 | 4.2 | 45 | -8.1 | 3.7 | 48 | 16.0% | -1.90 [-3.51, -0.29] | | 0 / A |
| Ferkh.2024 | -15.6 | 5.5 | 86 | -11.3 | 3.6 | 86 | 21.6% | -4.30 [-5.69, -2.91] | | |
| Fine.2020 | -14.9 | 6.5 | 36 | -11.6 | 7.1 | \$7 | 5.3% | -3.30 [-6.11, -0.49] | | 7 / / / |
| Singulane,2024 | -11.7 | 5.9 | 89 | -11 | 4 | 131 | 21.1% | -0.70 [-2.10, 0.70] | | |
| Slostad,2024 | -11 | - 4 | 32 | -9 | 3 | 53 | 16.2% | -2.00 [-3.60, -0.40] | | |
| Total (95% Cl) | | | 405 | | | \$19 | 100.0% | -2.02 [-2.66, -1.37] | • | |
| Heterogeneity: Chill | - 17.73, | df = | 5 (P = (| 0.003);1 | $1^2 = 7$ | 2% | | ana ang ang ang ang ang ang ang ang ang | | |
| Test for overall effect | t: Z = 6.1 | 12 (P | < 0.00 | (100 | | | | | AL ATTR | |
| | | | | | | | | | | - |
| В | | | | | | | | | | E +1 HARD |
| | | AL. | | | ATTR | | | Mean Difference | Mean Difference | |
| Study or Subgroup | Mean | SD | Total | Mean | SD | Tota | l Weigh | t IV, Fixed, 95% CI | IV, Fixed, 95% CI | |
| Aimo,2022 | \$4.3 | 9 | 117 | 50 | 9.7 | 144 | 4 33.7 | 4.30 [2.03, 6.57] | | |
| Cappell,2015 | 57.6 | 9.2 | 45 | 49.1 | 12.1 | 41 | 5 9.2 | 8.50 [4.15, 12.85] | | - + · |
| Ferkh,2024 | 57 | 7.5 | 86 | \$2.7 | 9 | 8 | 5 28.41 | 4.30 [1.82, 6.78] | | 7 × ** |
| Fine.2020 | 55 | 10 | 36 | 48 | 9 | 5 | 7 10.85 | 6 7.00 [2.98, 11.02] | | |
| Singulane,2024 | 51 | 14 | 89 | 45 | 14 | 131 | 1 12.31 | 6.00 [2:23, 9.77] | | |
| Zadok,2021 | 54.7 | 11.7 | 31 | 48.2 | 11.6 | 36 | 5 5.00 | 6.50 [0.90, 12.10] | | |
| Total (95% CI) | | | 404 | | | 502 | 2 100.05 | 5.31 (3.99, 6.63) | - | • X X |
| Heterogeneity: Chi2 = | 4.44.44 | - 5 | (P = 0. | 191.10 | - 200 | 25.63 | | | | |
| Test for overall effect | | | | | 104 | | | | -10 -5 0 5 10 AL ATTR | ³¹ 4 5 4 |
| | | | | | | | | | AL ATTA | _ |
| C | | | | | | | | | | F 10000 |
| | | AL | | 4 | TTR | | | Mean Difference | Mean Difference | A |
| Study or Subgroup | | | Total | Mean | | Total | Weight | IV, Fixed, 95% CI | IV. Fixed, 95% CI | |
| And the Party of t | 18 | 5.3 | 117 | 16.3 | 4.5 | 144 | 28.0% | 1.70 (0.49, 2.91) | | Po |
| Aimo,2022 | 16.8 | 4.1 | 45 | 15.8 | 3.7 | 48 | 16.2% | 1.00 [-0.59, 2.59] | | |
| Aimo,2022 Cappelli,2015 | | 5.5 | 86 | 17.6 | 5.3 | 86 | | 0.90 [-0.71, 2.51] | | + |
| | 18.5 | -4 | 36 | 12 | 7 | 57 | 8.2% | | | - 1 / |
| Cappelli,2015 | 18.5 | | | 14.2 | 4.1 | 131 | 24.0% | | | |
| Cappelli,2015 Ferkh,2024 Fine,2020 | 15 | | 89 | | | 36 | | 0.20 [-2.09, 2.49] | | |
| Cappelli,2015 Ferkh,2024 | | 5.3 | 31 | 14.4 | 3.9 | - 20- | | 0.20 [-2.09, 2.49] | | |
| Cappelli,2015 Ferkh,2024 Fine,2020 Singulane,2024 | 15 16.5 | 5.3 | | 14.4 | 3.9 | | | 1.59 [0.95, 2.23] | • | |
| Cappelli,2015 Ferkh,2024 Fine,2020 Singulane,2024 Zadok,2021 | 15 16.5 14.6 | 5.3 5.4 | 31 404 | | 209 723 | 502 | | and the second | • | |

А

| | | AL | | A | TTR | | | Mean Difference | | |
|-------------------------|----------|------|---------|---------|-------|-------|--------|----------------------|--|--|
| Study or Subgroup | Mean | SD | Total | Mean | SD | Total | Weight | IV, Fixed, 95% CI | | |
| Aimo,2022 | 14 | 3 | 117 | 17.4 | 3.7 | 144 | 23.0% | -3.40 [-4.21, -2.59] | | |
| Cappelli,2015 | 15.2 | 2.6 | 45 | 17.4 | 2.7 | 48 | 13.1% | -2.20 [-3.28, -1.12] | | |
| Fine,2020 | 14 | 3 | 36 | 17 | 3 | 52 | 9.7% | -3.00 [-4.25, -1.75] | | |
| Mori,2015 | 13 | 2 | 18 | 15 | 2.3 | 28 | 9,6% | -2.00 [-3.26, -0.74] | | |
| Saijo,2025 | 12.6 | 2.5 | 10 | 13.8 | 2.3 | 25 | 4.7% | -1.201-2.99, 0.598 | | |
| Singulane,2024 | 13.4 | 2.3 | 89 | 14.9 | 2.8 | 131 | 33.1% | -1.50 [-2.18, -0.82] | | |
| Slostad, 2024 | 14 | 3 | 32 | 16 | 4 | 53 | 6.8% | -2.00 [-3.50, -0.50] | | |
| Total (95% CI) | | | 347 | | | 486 | 100.0% | -2.24 [-2.63, -1.85] | | |
| Heterogeneity: Chi2 - | 15.37, | df = | 6 (P = | 0.02);1 | ř = 6 | 15 | | | | |
| Test for overall effect | : Z = 11 | 274 | P < 0.0 | 00001) | | | | | | |





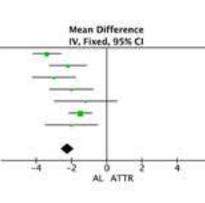

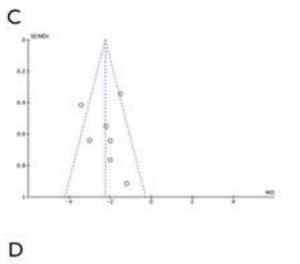

В

| Study or Subgroup | AL Mean SD Total | | ATTR Mean SD Total | | Mean Difference Weight IV, Fixed, 95% CI | | Mean Difference IV, Fixed, 95% CI | 1 ···· | | | | | |
|-------------------------|---------------------|--------|-----------------------|--------|---|-----|--------------------------------------|-----------------------|---------------------------------------|-------|-----|-------|---|
| Aimo,2022 | 13 | 3 | 117 | 15 | 3 | 144 | 24.2% | -2.00 [-2.73, -1.27] | | · · | | B | |
| Cappelli,2015 | 15 | 2.2 | . 45 | 16.3 | 2.1 | -48 | 16.9% | -1.30 [-2.18, -0.42] | | - 43- | 1 | | |
| Fine,2020 | 13 | 4 | 36 | 14 | 3 | 57 | 5,6% | -1.00 [-2.52, 0.52] | | | | - | |
| Mori,2015 | 12 | 1.7 | 18 | 15 | 2.6 | 28 | 8.4% | -3.00 [-4.24, -1.76] | | | 1 | 0 0 | |
| Saijo,2025 | 12.3 | 2.9 | 10 | 13 | 2.4 | 25 | 3.1% | -0.70 [-2.73; 1.33] | | | 16 | | |
| Singulane,2024 | 12.4 | 2.5 | 89 | 14.4 | 2.5 | 131 | 28.6% | -2.00 [-2.67, -1.33] | | 1 | 100 | • | |
| Slostad, 2024 | 14 | 3 | 32 | 16 | 3 | 53 | 7.5% | -2.00 [-3.32, -0.68] | | | 10 | 1 X | |
| Zadok,2021 | 13.4 | 2.3 | 31 | 15.4 | 3.9 | 36 | 5.7% | -2.00 [-3.\$1, -0.49] | · · · · · · · · · · · · · · · · · · · | 1.1 | 1 | A | |
| Total (95% CI) | | | 378 | | | 522 | 100.0% | -1.87 [-2.23, -1.51] | • | | | N | |
| Heterogeneity: Chil - | 7.67.0 | if = 7 | P = 0 | 361:12 | = 91 | 6 | | | 4 5 6 3 4 | | | | |
| Test for overall effect | t: Z = 10 | .17 (| P < 0.0 | 0001) | | | | | -4 -2 0 2 4 AL ATTR | 24 | 4 | 3 + 1 | 1 |

Echocardiographic Markers Differentaite Cardiac Amyloidosis Subtype

