# AI assisted method for efficiently generating breast

# ultrasound screening reports

Shuang Ge<sup>1</sup>, Qiongyu Ye<sup>2</sup>, Wenquan Xie<sup>1</sup>, Desheng Sun<sup>3</sup>, Huabin Zhang<sup>4</sup>, Xiaobo Zhou<sup>5</sup>, Kehong Yuan<sup>1</sup>

1 Graduate School at Shenzhen, Tsinghua University, Shenzhen, China

2 Shenzhen City Baoan District Women's and Children's Hospital, Shenzhen, China.

3 Shenzhen Hospital of Peking University, Shenzhen, China.

4 Beijing Tsinghua Changgung Hospital, Tsinghua University, Beijing, China

5 School of Biomedical Informatics, University of Texas Health Sciences Center at Houston, Houston TX 77030, USA

Corresponding author: Kehong Yuan (<u>yuankh@sz.tsinghua.edu.cn</u>); Huabin Zhang (<u>Huabinzhang@bjmu.edu.cn</u>)

# Abstract

Ultrasound is the preferred choice for early screening of dense breast cancer. Clinically, doctors have to manually write the screening report which is time-consuming and laborious, and it is easy to miss and miswrite. Therefore, this paper proposes a method for efficiently generating personalized breast ultrasound screening preliminary reports by AI, especially for benign and normal cases which account for the majority. Doctors then make simple adjustments or corrections to quickly generate final reports. The proposed approach has been tested using a database of 1133 breast tumor instances. Experimental results indicate this pipeline improves doctors' work efficiency by up to 90%, which greatly reduces repetitive work.

# Keywords

Ultrasound, reports, breast screening

# I Introduction

According to the 2020 Global Cancer Data(GLOBOCAN) statistical report, the proportion of breast cancer of new cases in 185 countries around the world is 11.7%, which has surpassed lung cancer (11.4%) as the most common cancer. The incidences of breast cancer in developed and developing countries are respectively 55.9/100,000 and 29.7/100,000<sup>[1]</sup>. The World Health Organization (WHO) has classified early breast cancer as a curable disease. Practice has shown that early screening for breast cancer can significantly reduce mortality<sup>[2-5]</sup>. The main methods of breast screening are ultrasound, mammography and MRI. Ultrasound can find more aggressive and smaller lesions, and has unique advantages in the examination of dense breast tissue. It has become the preferred breast screening method for Chinese women with its non-invasive, convenient and low-cost features<sup>[6, 7]</sup>.

The steps of breast ultrasound screening are as follows: the sonographer performs a routine examination and saves the suspicious images. The saved results will be stored in the database. The

doctor will diagnose according to the saved images and give some descriptive sentences corresponding to the images as a report. However, current ultrasound screening reports are usually unstructured, and few structured templates are also with fixed default values. As a result, doctors need 5 to 10 minutes to complete the ultrasound report, which takes up a lot of time<sup>[8]</sup>. Although the incidence rate of breast cancer is relatively high, in clinical screening, only 0.0559% of cases are malignant, while the screening results of "benign" and "normal" account for the vast majority<sup>[3]</sup>. Therefore, research focusing on benign or normal ultrasound breast AI reports is of great significance in terms of optimizing clinical workflows.

In this article, based on the BI-RADS lexicon based sonographic features and structured mode, a method for AI to efficiently generate ultrasound breast screening reports is proposed, especially for benign or normal cases, to give an intelligent structured description of ultrasound images. Based on the AI report, the doctor can quickly generate the report by making simple adjustments or corrections. This method aims to reduce the repetitive workload of doctors, shorten the time for generating diagnostic reports, and improve doctors' work efficiency.

# **II Related work**

In clinical practice, doctors give out a medical report after routine examination. Writing the report is time-consuming and laborious, which increases the workload of the doctor. Miswriting and omissions occur from time to time, especially for cases where there is no report template. Therefore, providing structured medical reports is not only an indispensable process, but also a very critical part of the entire inspection process. Study in <sup>[9]</sup> explained the importance of structured case reports. Wei M et al.<sup>[10]</sup> extracted the characteristic information of the lesion from the report to generate structured data.

In recent years, research on the automatic generation of AI-assisted diagnostic reports has been increasing, but most of the research has focused on standardized medical images such as MRI, CT, and X-ray. Although there are related studies on the classification of benign and malignant ultrasound images<sup>[11-15]</sup>, there are no outstanding results for the automatic generation of ultrasound diagnostic reports. In the research of breast MRI report assistant system, He Y J et al.<sup>[16]</sup> used Fuzzy C-means (FCM) to determine the breast area and tissue classification, and determined the tumor shape and its margin characteristics according to the segmentation results of the FSCSM (floating support-pixel correlation statistical method). Finally, these parameters were used to assist doctors in generating diagnostic reports. Syeda-Mahmood et al. used the Fine Finding Labels (FFL) to compare and extract the information in the clinical report library of chest X-rays to automatically generate diagnostic reports<sup>[17]</sup>. Gale W and others extracted key information from medical images, converted the key information into text descriptions, and finally automatically generated an interpretable diagnostic report for pelvic X-rays<sup>[18]</sup>.

In this study, we artificially obtained key features from breast ultrasound reports, based on the BI-RADS sonographic features and clinical experience, the features were described in structured language. Our model can automatically generate AI breast ultrasound screening reports based on ultrasound images, aiming to assist doctors in improving the efficiency of clinical screening and reducing repetitive report writing.

# III Method

The model proposed in this paper to assist doctors in efficiently generating ultrasonic breast screening report is shown in Fig. 1. Physicians who perform clinical breast ultrasound screening usually retain some of the ultrasound images to input our model. The model is a combination of multiple classifiers. For each image, feature terms of benign tumor and a reference to classify the tumor as benign or malignant are generated and presented in the preliminary report. The doctor can further classify the tumors as benign or malignant. If the tumors are benign, the doctor then make a simple scan or slight change according to the results of the preliminary AI report to finally confirm and output the diagnostic report. For tumors judged by the doctor as malignant, the doctor needs to manually type some descriptions to generate the manual report. If the images are normal tissue, the doctor can directly give the conclusion of "normal" without additional feature description.

The preliminary AI report in AI-assisted Model mainly consists of the following three parts :(1) The discriminant results of benign or malignant (2) The structured descriptions based on the shape, echo pattern and posterior acoustic feature of the lesion; (3)The fixed feature description template including boundary, orientation and margin, etc.

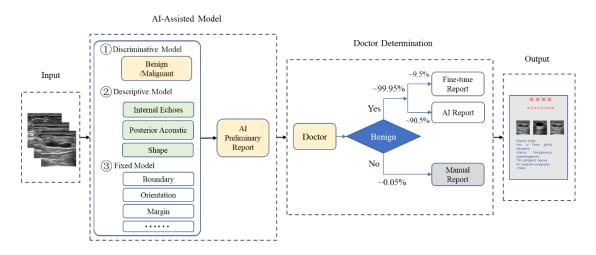

Figure 1 System Architecture Diagram

## A. Discriminative Model: Benign or Malignant

A deep network structure with automatic feature extraction is used to train the classifier. In training phase images which are labeled as benign or malignant are trained end-to-end. Due to the small scale of medical image datasets and lack of sufficient information to establish relationships between low-level semantic features, the performance of pure Transformer network based on ViT and DeiT is not satisfactory in medical image classification<sup>[19, 20]</sup>. Therefore, we apply Transformer +CNN, which combines Transformer and CNN, and has achieved good results in the classification of benign and malignant breast tumors, indicating that the combination of Transformer and CNN is expected to assist in the solution of more practical problems in the field of medical images.

The model based on the combination of CNN and Transformer is shown in Fig. 2. It is mainly composed of the following parts: (1)CNN extracts low-level visual and semantic features. Through the convolution layer and pooling layer, the main features are retained, while some useless information is removed. Residual connection can effectively prevent network learning difficulties caused by the disappearance of deep network gradient, which is helpful to improve the effectiveness of feature extraction<sup>[21]</sup>. (2)In the transition part from CNN to Transformer, the linear projection

layer of image patches is used to represent the image information in the form of vector, at the same time, position embeddings are added to the patch embeddings, and a learnable category embedding vector with the same dimension is concatenated with the embedding of input image.(3)The Attention channel is adopted to extract visual information between image patches in Transformer module, and the self-attention mechanism gives higher weight to important information to strengthen local Attention between patches.(4)Layer normalization and multi-layer perception are used to screen the extracted features, and finally the benign and malignant normalized probability scores are output through the SoftMax layer.

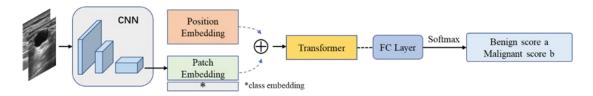

Figure 2 Transformer + CNN Network structure diagram

## B. Discriminative model based on focal features

Although we have given the results of the benign and malignant judgment of AI-assisted diagnosis in Section III.A., benign and disease-free cases account for the majority of the actual screening work, which makes it difficult to reduce the workload of doctors with the model of pure benign and malignant judgment. Therefore, based on the key features of ultrasound images, this paper constructs a structured report generation model to assist doctors to generate diagnostic reports efficiently.

The American Society of Radiology BI-RADS ultrasonographic descriptors are shown in Table 1<sup>[22]</sup>, which contain key terms in ultrasound reporting expressed in structured language.

Shape	Margin	Boundary	Echo Pattern	Posterior Acoustic Feature	Orientation
Oval Round Irregular	Circumscribed Angular Indistinct Microlobulated Spiculated	Abrupt interface Echogenic halo	Anechoic Hyperechoic Complex Hypoechoic Isoechoic Heterogeneous	No posterior features Enhancement Shadowing Combined pattern	Parallel Non-parallel

Table 1<sup>[22]</sup> US BI-RADS ultrasonographic descriptors

Based on clinical experience, terms commonly used in ultrasound reports are listed in Table 2. We summarize the 3, 4, and 5 columns of benign signs by merging the same features and distinguishing different signs. Finally, the key terms in benign reports are shown in Table 3.

Feature	Cancer	Cyst	Fibroadenoma	Benign Ultrasound Features
Shape	Irregular Round	Oval Round	Oval	Oval
Margin	Microlobulated Indistinct Angular	Circumscribed	Circumscribed 3-4 gentle lobulations	Circumscribed

Table 2 Ultrasound Features of Cancer, Cysts, and Fibroadenomas

	Spiculated			
Boundary	Echogenic halo	Abrupt	Abrupt	Abrupt
Orientation	Not parallel "Taller than wide"	Parallel "Wider than tall"	Parallel "Wider than tall"	Parallel
Internal Echoes	Heterogeneous Complex	Anechoic	Hypoechoic Homogeneous	Hypoechoic Homogeneous Echogenic
Posterior Acoustic Features	Shadowing Combined	Enhancement	Can be anything	
Other	Duct extension Very hypoechoic	No malignant features	No malignant features	No malignant features

Table 3 Key terms in benign reports						
Shape	Internal Echoes Posterior Acoustic Boundary Orientation Margin					
		Feature				
Oval/Round	Homogeneous	Enhancement	Abrupt	Parallel	Circumscribed	
Not very regular	Anechoic	Can be anything				

As can be seen in Table 3, benign cases have the same characteristics in three aspects, including the boundary, the orientation and the margin of the mass, while there are only major differences in the shape, internal echoes and posterior acoustic features. The discriminative model is based on the characteristics of the lesion. For every lesion, the model generates a structured benign report based on the shape, the internal echoes, and the posterior features of the mass, other features (including boundary, orientation, and margin) are given as benign features by default.

If the doctor decides that the image does not contain malignant features, he can finally confirm and generate a benign case report by simply skimming or fine-tuning the report. If the doctor determines that the detection is normal, the structured report statement can be output directly to report the patient's examination result as BI-RADS 1 without additional characteristic descriptions. Otherwise, the doctor needs to give a more detailed description of the lesion features as a manual report.

In this paper, for benign breast ultrasound, the CNN method is adopted for feature extraction, and Resnet50 is used as the backbone of the network. The full-connection layer feature vectors are input into the SVM<sup>[23]</sup> classifier for training, then the final trained model is used for later prediction. At the same time, the VGG<sup>[24]</sup> method is used for end-to-end training, and a better classification effect has been achieved, indicating that there is still a lot of room for improvement in the accuracy of the classification of benign features.

# **IV Result**

### A. Discriminative Model: Benign and malignant classification

For breast tumors labeled as benign or malignant, Transformer + CNN was trained and validated end-to-end. Compared with Transformer baseline model and Resnet50 baseline model, Transformer + CNN achieves the same effect as the pure CNN network with or without transfer learning.

### 1) Dataset

Data were collected from Shenzhen Hospital of Peking University and Shenzhen City Baoan District Women's and Children's Hospital. A total of 4128 breast ultrasound images were collected, including 2064 Benign images and 2064 Malignant images. The images were taken from different manufacturers, including Philips, Mindray, Hitachi, GE etc., which increasing the diversity of the data (The collection and analysis of subjects' breast ultrasound data in this study were approved by the Ethics Committee of Shenzhen Hospital of Peking University and Shenzhen Bao' an Maternal and Child Health Hospital). The division of the data set is shown in Table 4.

	Table 4 Dataset division					
Trair	ning set	Validatio	on set	total		
benign	malignant	benign	malignant			
1869	1869	195	195	4128		

Five highly qualified doctors labeled the data independently, each of whom also examined the images labeled by other doctors.

### 2) Parameters setting

Transformer + CNN network used Resnet50 as the network backbone of CNN baseline model, and obtained  $14 \times 14$  size output feature map after 16 times downsampling as the input of Transformer. The model was optimized by adaptive gradient descent method and the cross-entropy loss function was used as the objective function. In order to reduce overfitting, the weight decay coefficient was set to 0.0001.

Pre-training model: The pre-trained weights on Imagenet1k data set were used to fine-tune the current data set. In the experiment, Transformer + CNN network were only frozen part of the weights of Resnet50 network layer and fine-tuned the parameters of the last network layer. Transformer did not carry out weight transfer, but trained from the beginning.

#### 3) Metrics

The evaluation indexes of the classification model are shown in Table 5, including Precision, Recall, and F1 score ( $\beta = 0.9$ ), and their formulas are also expressed.

Table 5 Metrics				
Metrics	Formulas			
Precision	$\frac{TP}{TP + FP}$			
Recall	$\frac{TP}{TP + FN}$			
F1 (β=0.9)	$F_1 = \frac{(1+\beta^2) \times P \times R}{(\beta^2 \times P) + R}$			

Where TP, FP, FN, TN represent true positive, false positive, false negative and true negative respectively. See Fig. 3. for the confusion matrix.

Prediction Label	Positive	Negative
Positive	TP	FN
Negative	FP	TN

Figure 3 Confusion Matrix

In this paper, receiver operating characteristic (ROC) curves and the area under the curve (AUC) are also used to evaluate the model performance.

#### 4) Results

For the benign and malignant classification model, the effectiveness of Transformer + CNN model in classifying benign and malignant breast lesions is proved by comparing with Resnet50 baseline model. When a doctor makes a diagnosis with the assistance of our model, the probability of missed diagnosis and misdiagnosis could be greatly reduced. Table 6 lists the results of different models.

Table 6 Results of different models					
Model	Р	R	F1	AUC	
Transformer	0.8643	0.8821	0.8722	0.9391	
Transformer pretrained	0.8325	0.8418	0.8363	0.9260	
Resnet50	0.8821	0.8821	0.8821	0.9522	
Resnet50 pretrained	0.9581	0.9385	0.9492	0.9799	
Transformer +CNN	0.8895	0.8667	0.8791	0.9556	
Transformer +CNN pretrained	0.9574	0.9231	0.9418	0.9755	

Fig. 4. draws the classification confusion matrix of Transformer +CNN and the ROC curve of each model. It can be seen that the pure Transformer model cannot achieve good feature extraction capability on small scale data sets, while the combination of Transformer and CNN can achieve fairly capability of feature extraction and selection to that of traditional CNN.

The accuracy of pretrained Transformer + CNN is 95.47%, the recall rate is 92.31%, the F1 score is 0.9418 and the AUC is 0.9755. The accuracy of pretrained CNN is 95.81%, the recall rate is 93.85%, the F1 score is 0.9492.

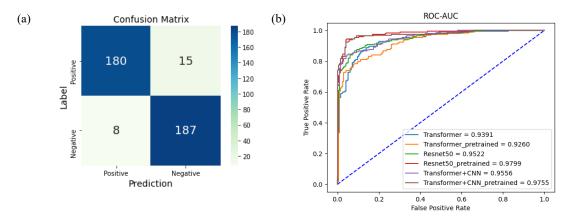

Figure 4.(a)Confusion Matrix of Transformer + CNN. (b)ROC curves and AUC values of all models.

# **B.** Description Model: Benign feature classification

### 1) Dataset

In this paper, 873 ultrasound reports with benign diagnosis were selected for structural information extraction. Among them, images without description or images with special description are all special cases, so they are excluded from the experiment. After reappraisal by doctors, the images with exact description were classified according to the characteristics of lesions. The statistics of the sample numbers of various characteristics are shown in Table 7.

Table 7 Dataset of all features						
Feature	Training set		Validation set		Total	
Posterior Acoustic Feature	Enhancement (class 0)	Can be anything (class 1)	Enhancement	Can be anything		
	57	516	15	130	718	
Internal Echoes	Homogeneous (class 0)	Anechoic (class 1)	Homogeneous	Anechoic		
	296	224	74	56	650	
Shape	Not very regular (class 0)	Oval/Round (class 1)	Not very regular	Oval/Round		
	30	511	8	127	676	

In addition, the benign reports of five doctors were selected to further test the results of the trained model, and the images involved in the test set were not included in the training set or the verification set, so as to verify the generalization ability of the model. The statistics of the ultrasound images of each doctor are shown in Table 8, and the inadequately described samples have been removed.

Table 8 Number of samples of each doctor					
NAME	Internal	Posterior	Shape		
	Echoes	Acoustic			
Doctor1	45	43	46		
Doctor2	41	41	41		
Doctor3	45	42	45		
Doctor4	32	32	32		
Doctor5	26	26	26		

Average	37.8	36.8	38	
---------	------	------	----	--

## 2) Parameters setting

In order to solve the problem of unbalanced number of categories of classified samples, data enhancement methods such as rotation, brightness adjustment and contrast adjustment were used to expand the unbalanced category. The posterior acoustic feature-*Enhancement* was expanded from 72 samples to 792 samples, and the shape-*Not very regular* was expanded from 38 samples to 570 samples. The internal echoes-*Homogeneous* was expanded from 370 samples to 740 samples and the internal echoes-*Homogeneous* was expanded from 280 samples. See Table 9 for total dataset after augmenting. The data were classified according to their labels, and the features were extracted by CNN through end-to-end training. The extracted features were then fed into SVM classifier for further training, the final trained model was used for verification. The optimal parameters of the SVM classifier were selected by the automatic parameter search method. At the same time, we also tried VGG19 network to extract and classify the features, and obtains better classification result.

Table 9 Dataset of augmentation

Feature	Internal Echoes	Posterior Acoustic Feature	Shape
Train	1256	1180	966
Validation	314	288	242
Test	189	184	190
Total	1759	1652	1398

## 3) Model evaluation

In the experiment, accuracy was used to evaluate the classification results of the model for each feature, which is calculated as follows:

#### Classified as positive samples

Classified as positive samples+Classified as negative samples

Furthermore, the accuracy of model features was used as a qualitative index to improve the work efficiency of doctors. Due to the wrong judgment of the model, the doctor needs to click the mouse for manual input or select other features through options. However, if the model is correct, the doctor does not need to make any changes, which greatly improves the efficiency of report writing.

## 4) Results

In the validation set, the performance of CNN+SVM feature classification model and VGG network are shown in Table 10 and the specific reference of "category 0" or "category 1" of each feature are in Table 7. For example, for internal echo, "category 0" means that the internal echo is homogenous, and "category 1" means anechoic.

Table 10 Results on validation set

Feature	SVM(class 0)	SVM(class 1)	VGG(class 0)	VGG(class 1)
Internal Echoes	0.7115	0.7278	0.5316	0.5

Posterior Acoustic	0.843	0.8707	0.9206	0.9197
Shape	0.8966	0.8571	0.7736	0.9396

Results of accuracy assessments for internal echo, posterior acoustic feature, and mass shape in the five-physician test set are shown in Table 11 and Table 12. At the same time, it should be noted that the evaluation criteria of different doctors could not be unified, and there were some subjective factors for each doctor, but the results showed the validity of the model to some extent and is of great significance in expediting clinical workflows and improving doctor efficiencies.

NAME	Internal	Posterior	N2	Shape	N3	Internal	N1
	Echoes	Acoustic				Echoes1	
Doctor1	0.4889	0.6744	43	0.9130	46	0.6923	45
Doctor2	0.5122	0.8293	41	0.6585	41	0.5000	41
Doctor3	0.5111	0.5000	42	0.6000	45	0.7857	45
Doctor4	0.5625	0.7187	32	0.6562	32	0.6129	32
Doctor5	0.6154	0.4615	26	0.9615	26	0.7895	26
Average	0.5289	0.6448	36.8	0.7473	38	0.6729	37.8

Table 11 CNN+SVM

Table12 VGG

NAME	Internal	Posterior	N2	Shape	N3	Internal	N1
	Echoes	Acoustic				Echoes1	
Doctor1	0.6222	0.8139	43	0.9783	46	0.6429	45
Doctor2	0.4878	0.9268	41	0.7073	41	0.7561	41
Doctor3	0.5000	0.8125	42	0.8750	45	0.7619	45
Doctor4	0.5385	0.7692	32	0.9615	32	0.8437	32
Doctor5	0.6000	0.8333	26	0.9111	26	0.6087	26
Average	0.5471	0.8331	36.8	0.8833	38	0.7247	37.8

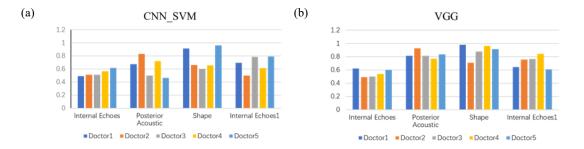

Figure 5 Histogram of test set results by CNN+SVM(a) and VGG(b) respectively.

The histogram of test set results is shown in Fig. 5. The classification probability of internal echoes is about 0.5 (as shown in the first column of Fig. 5 (a) and (b)), which is similar to random classification. According to clinicians' experience, when the internal echo is anechoic, the mass is usually cystic. Due to the large amount of water in the mass, the posterior features are often enhancement. Therefore, feature fusion method was adopted in this paper to classify the internal echoes. We used 1/0 represents yes/no enhancement of the posterior acoustic and 1/0 represents anechoic/homogeneous of the internal echo, thus the results can be divided into four categories, as shown in Table 13.

Table	13
raute	15

	Homogeneous	Anechoic
Enhancement	00	01
Can be anything	10	11

It should be noted that "00" in the above four results is extremely unlikely to occur, so the remaining three conditions are classified into sub-categories, and then the accuracy of internal echoes is deduced from the results of fine-grained classification. The results of VGG model are shown in Table 12 "Internal Echoes1", and the last column of histogram Fig.5 (b). The accuracy of internal echoes is significantly improved compared with that before feature fusion. According to the above results, a complete ultrasonic report can be generated by filling the preliminary report with *if-then* rules. For the lesions judged as benign, the orientation of the tumor is parallel to the skin by default, the margin of the tumor is circumscribed and the boundary is abrupt, these are key features to distinguish benign from malignant. And for BI-RADS 2 and BI-RADS 3, these features are completely consistent, which can be automatically generated in the report of benign cases without any additional judgment.

Finally, the breast ultrasound report automatically generated is shown in Figure 6 according to the classification results of benign or malignant and the classification of benign features.

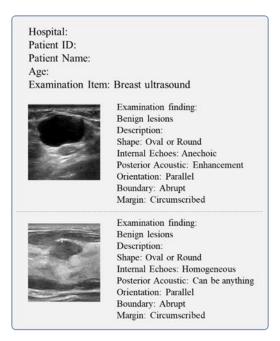

Figure 6 Example of breast ultrasound report generated

Furthermore, the comprehensive accuracy of the model's feature determinations is used as the evaluation index to improve the work efficiency of doctors, only the cases judged benign by doctors are considered. The VGG model is adopted to average the accuracy of the three features based on the average accuracy results from the five doctors. The statistical calculation of the six benign features are shown in Table 14 "Average Of All". It can be seen that for benign cases, compared with non-intelligent structured reports based on fixed templates or with drop-down options, doctors can save more than 90% of the repetitive work that requires manual input or mouse click for selection.

Feature	Posterior Acoustic	Shape	Internal Echoes1	Average	Boundary	Orientation	Margin	Average Of All
N	184	190	189	187.65	190	190	190	37.77
Precision	0.8331	0.8833	0.7247	0.8137	1.0	1.0	1.0	0.9074

Table 14 Evaluation index and comprehensive index of all features

# V Discussion

Based on AI generation of breast ultrasound diagnosis report and assisting doctors perform breast screening work, we can not only improve clinical efficiency, but also provide data support for the intellectualization and popularization of structured clinical ultrasound diagnosis reports in the future through the collection and analysis of big data.

For structured reports, there is still a lot to do in the diversity and accuracy of feature description. Future studies will generate more personalized ultrasound screening reports based on this study. In addition, our model is not yet able to describe the left/right breast, we can only generate the corresponding report according to the order of the images selected. Distinguishing between left

and right breast images remains a challenge for report generation tasks.

It is of great clinical significance for AI to assist doctors to efficiently generate breast ultrasound reports. We also believe that structured and intelligent diagnosis reports can greatly relieve doctors' work pressure and will be widely used in early breast cancer screening.

# **VI** Conclusion

In this paper, an AI-assisted method for doctors to efficiently generate ultrasound breast screening reports was proposed, and reports written by different doctors were used to test the model, which proved the accuracy and effectiveness to some extent. The innovation of this paper is to effectively extract the image features of ultrasound benign breast cases and automatically generate the reporting terms. Compared with simple lesion detection or segmentation, our model can effectively reduce nearly 90% of the workload. It improves the efficiency to write ultrasound report, expedites clinical workflows, and is benefit for large-scale breast cancer screening. Personalized report generation is more widely recognized by doctors in clinical practice compared with non-intelligent reports based on fixed templates or containing options to fill in the blanks.

## Acknowledgements

This research was supported by Foundation of Shenzhen Science and Technology Planning Project (NO. GJHZ20200731095205015 and JSGG20191129103020960) and the International Cooperation Foundation of Tsinghua Shenzhen International Graduate School (No. HW2021001).

# **Declaration of conflicting interests**

The Author(s) declare(s) that there is no conflict of interest.

## References

[1] Sung H, Ferlay J, Siegel R L, et al. Global Cancer Statistics 2020: GLOBOCAN Estimates of Incidence and Mortality Worldwide for 36 Cancers in 185 Countries [J]. CA Cancer J Clin, 2021, 71(3): 209-49.

[2] Etzioni R, Urban N, et al. The case for early detection [J]. Nature Reviews Cancer, 2003, 3(4): 243-52.

[3] Siegel RL, Miller KD, Jemal A. Cancer statistics, 2020 [J]. CA Cancer J Clin, 2020, 70(1): 7-30.

[4] Duffy S W, Vulkan D, Cuckle H, et al. Effect of mammographic screening from age 40 years on breast cancer mortality (UK Age trial): final results of a randomised, controlled trial [J]. The Lancet Oncology, 2020, 21(9): 1165-72.

[5] Chen W, Zheng R, Baade PD, et al. Cancer statistics in China, 2015 [J]. CA Cancer J Clin, 2016, 66(2): 115-32.

[6] Madjar H. Role of Breast Ultrasound for the Detection and Differentiation of Breast Lesions [J]. Breast Care (Basel), 2010, 5(2): 109-14.

[7] Brem R F, Lenihan M J, Lieberman J, et al. Screening breast ultrasound: past, present, and future [J]. AJR Am J Roentgenol, 2015, 204(2): 234-40.

[8] Jing B, Xie P, Xing E. On the Automatic Generation of Medical Imaging Reports. ACL. 2018;2577– 2586.

[9] ORTEGA-LOUBON C, CULQUICHICON C, CORREA R. The Importance of Writing and Publishing Case Reports During Medical Training [J]. Cureus, 2017, 9(12): e1964.

[10] Bhatia S K, Tiwari S, Mishra K K, et al. Advances in Computer Communication and Computational Sciences Proceedings of IC4S 2018. Springer Nature Singapore Pte Ltd; 2019.

[11] M. Wei, Y. Du, X. Wu and J. Zhu, "Automatic Classification of Benign and Malignant Breast Tumors in Ultrasound Image with Texture and Morphological Features," 2019 IEEE 13th International Conference on Anti-counterfeiting, Security, and Identification (ASID); 2019, pp. 126-130.

[12] A. Hijab, M. A. Rushdi, M. M. Gomaa and A. Eldeib, "Breast Cancer Classification in Ultrasound Images using Transfer Learning," 2019 Fifth International Conference on Advances in Biomedical Engineering (ICABME), 2019, pp. 1-4.

[13] ZEIMARANI B, COSTA M G F, NURANI N Z, et al. Breast Lesion Classification in Ultrasound Images Using Deep Convolutional Neural Network [J]. IEEE Access, 2020; 8, pp. 133349-59.

[14] Minavathi M, Murali. S, Dinesh M S. Classification of Mass in Breast Ultrasound Images using Image Processing Techniques[J]. International Journal of Computer Applications, 2012, 42(10):29-36.

[15] Chen Y, Ling L, Huang Q. Classification of breast tumors in ultrasound using biclustering mining and neural network; proceedings of the 2016 9th International Congress on Image and Signal Processing, BioMedical Engineering and Informatics (CISP-BMEI), F, 2016 [C].

[16] He Y J, Yang S C, Jhao Y B. Breast MRIs Reporting Aided System; proceedings of the International Symposium on Computer, F, 2016 [C].

[17] Syeda-Mahmood T, Wong K, Gur Y, et al. Chest X-ray Report Generation through Fine-Grained Label Learning[M]. 2020.

[18] Gale W, Oakden-Rayner L, Carneiro G, et al. Producing radiologist-quality reports for interpretable artificial intelligence[J]. 2018.

[19] Yin Dai, Yifan Gao. TransMed: Transformers Advance Multi-modal Medical Image Classification.[J]. arXiv preprint arXiv:2103.05940

[20] Jieneng Chen, Yongyi Lu. TransUNet: Transformers Make Strong Encoders for Medical Image

Segmentation. [J]. arXiv preprint arXiv:2102.04306

[21] He K, Zhang X, Ren S, et al. Deep Residual Learning for Image Recognition [J]. 2016, 770-8.

[22] Yoon J H, Kim M J, Lee H S, et al. Validation of the fifth edition BI-RADS ultrasound lexicon with comparison of fourth and fifth edition diagnostic performance using video clips [J]. Ultrasonography, 2016, 35(4): 318-26.

[23] Chen, P.-H., Lin, C.-J. and Schölkopf, B. A tutorial on v-support vector machines. Appl. Stochastic Models Bus. Ind., 2005;21:111-136.

[24] Simonyan K, Zisserman A. Very Deep Convolutional Networks for Large-Scale Image Recognition[J]. CoRR, 2015;abs/1409.1556.